

# Diagnostic utility of invasive EEG for epilepsy surgery: Indications, modalities, and techniques

\*Prasanna Jayakar, †Jean Gotman, ‡A. Simon Harvey, §André Palmi, ¶Laura Tassi, #Donald Schomer, †Francois Dubeau, \*\*Fabrice Bartolomei, ††Alice Yu, ‡‡Pavel Kršek, §§Demetrios Velis, and ¶¶Philippe Kahane

*Epilepsia*, 57(11):1735–1747, 2016  
doi: 10.1111/epi.13515

## SUMMARY

Many patients with medically refractory epilepsy now undergo successful surgery based on noninvasive diagnostic information, but intracranial electroencephalography (IEEG) continues to be used as increasingly complex cases are considered surgical candidates. The indications for IEEG and the modalities employed vary across epilepsy surgical centers; each modality has its advantages and limitations. IEEG can be performed in the same intraoperative setting, that is, intraoperative electrocorticography, or through an independent implantation procedure with chronic extraoperative recordings; the latter are not only resource intensive but also carry risk. A lack of understanding of IEEG limitations predisposes to data misinterpretation that can lead to denying surgery when indicated or, worse yet, incorrect resection with adverse outcomes. Given the lack of class I or 2 evidence on IEEG, a consensus-based expert recommendation on the diagnostic utility of IEEG is presented, with emphasis on the application of various modalities in specific substrates or locations, taking into account their relative efficacy, safety, ease, and incremental cost-benefit. These recommendations aim to curtail outlying indications that risk the over- or underutilization of IEEG, while retaining substantial flexibility in keeping with most standard practices at epilepsy centers and addressing some of the needs of resource-poor regions around the world.

**KEY WORDS:** Epilepsy surgery, Intracranial EEG, Indications, Utility.



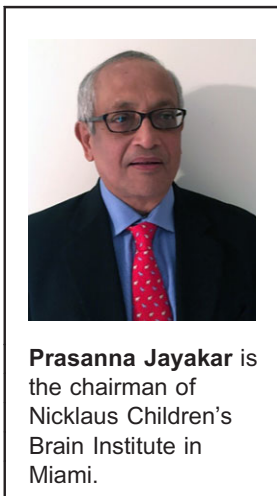

Prasanna Jayakar is the chairman of Nicklaus Children's Brain Institute in Miami.

Epilepsy surgery is now widely used for the management of both adult and pediatric patients with medically refractory focal epilepsy. Resection strategies can often be defined through noninvasive diagnostic techniques, but a subgroup of patients may require additional information that

can be obtained only from intracranial electroencephalography (IEEG) studies. Although the progress in noninvasive diagnostic techniques has reduced the need for IEEG in some settings, this trend is partially offset by the wider etiological spectrum and complexity of cases being considered

Accepted August 2, 2016; Early View publication 28 September 2016.

\*Brain Institute, Nicklaus Children's Hospital, Miami, Florida, U.S.A.; †Montreal Neurological Hospital and Institute, McGill University, Montréal, Quebec, Canada; ‡The Royal Children's Hospital, University of Melbourne, Melbourne, Victoria, Australia; §Services of Neurology and Neurosurgery, Hospital São Lucas, Porto Alegre, Brazil; ¶Claudio Munari Epilepsy Surgery Center, Niguarda Hospital, Milan, Italy; #Harvard University, Boston, Massachusetts, U.S.A.; \*\*Service of Neurophysiology Clinic, Public Hospital of Marseille, Marseille, France; ††Neurology Department, Taipei Veterans General Hospital and National Yang Ming University, Taipei, Taiwan; ‡‡Department of Pediatric Neurology, Motol University Hospital, Charles University, Prague, Czech Republic; §§Epilepsy Surgery Program, Free University Medical Center (VUmc), Amsterdam, The Netherlands; and ¶¶GIN INSERM U1216, Grenoble-Alpes Hospital and University, Grenoble, France

Address correspondence to Prasanna Jayakar, Brain Institute, Nicklaus Children's Hospital, 3100 SW 62nd Avenue, Miami, FL 33156, U.S.A. E-mail: prasanna.jayakar@mch.com

Recommendations on behalf of the Neurophysiology Task Force, Commission on Diagnostic Methods, International League Against Epilepsy.

This report was written by experts selected by the International League Against Epilepsy (ILAE) and was approved for publication by the ILAE. Opinions expressed by the authors, however, do not necessarily represent official policy or position of the ILAE.

Wiley Periodicals, Inc.

© 2016 International League Against Epilepsy

## KEY POINTS

- A consensus-based expert recommendation on the diagnostic utility of IEEG is presented
- It provides an overview of various IEEG modalities, emphasizing their strengths, limitations, and risks
- The general indications for IEEG usage are proposed followed by specific scenarios for which each IEEG modality is believed to be best suited

for surgery, the establishment of many more epilepsy centers willing to carry out IEEG, and the increasing confidence in the safety of IEEG.

Recommendations published through the joint efforts of the International League Against Epilepsy (ILAE) Diagnostic Methods Commission and the Pediatric Epilepsy Surgery Task Force<sup>1</sup> helped to standardize the overall evaluation process and guide utilization in specific substrates commonly encountered in children. Even so, epilepsy center experiences and biases continue, especially related to IEEG use. Although some centers are comfortable performing surgical resections based entirely on noninvasive data, especially in the presence of a magnetic resonance imaging (MRI) lesion, others regularly pursue intraoperative electrocorticography (ECoG) or extraoperative IEEG assessments to tailor resections. Extraoperative IEEG is not only resource intensive but carries risk of adverse effects.<sup>2-4</sup> Furthermore, some centers rely on a single IEEG modality almost exclusively, whereas others adapt the modality they believe is best suited clinically for each case. Thus, there is a need to further define the continuing role of IEEG and standardize its use.

These recommendations address the indications for IEEG, with emphases on the various modalities and techniques of IEEG recording. The general IEEG indications are outlined first and then further specified in the context of the strengths, limitations, and risks of each modality. Recognizing that a unified IEEG strategy that is acceptable to all epilepsy centers is unachievable, the recommendations are devised to minimize overutilization and underutilization, especially that which could jeopardize patient care. The intent is not to enforce changes in current practices at established epilepsy centers, but rather to present options that are believed to be reasonable in light of available data and experience, thus retaining substantial flexibility in each center's ability to design its IEEG protocols.

## METHODOLOGY

A panel formed from the ILAE Neurophysiology Task Force of the Diagnostic Methods Commission reviewed literature on the utility of IEEG in presurgical evaluation using

the American Academy of Neurology guidelines.<sup>5</sup> This review revealed that there is no class 1 or 2 evidence that supports IEEG application in specific clinicopathologic settings. Data interpretation was confounded by several factors: (1) most studies combine adult and pediatric age groups and include patients with heterogeneous pathophysiologic substrates; (2) IEEG sensitivity and specificity is difficult to assess without the availability of a "gold standard" to define the epileptogenic zone, the closest approximation being the outcome after resection; (3) access to and use of IEEG vary considerably across centers; and (4) comparison of studies is difficult as there is usually a bias with the specific IEEG modality at any given center.

Given the lack of class 1 and class 2 evidence, a consensus opinion of a broad-based global panel of experts was deemed appropriate. Special consideration was given to the known strengths and limitations, risks, and incremental costs versus perceived effectiveness of each modality. The panel assumed that each epilepsy center has a multidisciplinary team with appropriate standard of proficiency and the minimal diagnostic capabilities required.<sup>1</sup> The panel recognized that resource-limited regions of the world face unique challenges, with limited access to costly extraoperative IEEG technologies or expertise.

## BACKGROUND CONSIDERATIONS

The primary goal of IEEG is to "complement" the noninvasive evaluation in guiding surgical resections by providing more precise information on the localization of the presumed epileptogenic zone (EZ) and its relationship to eloquent cortex (EC) via electrical stimulation mapping (ESM). The term EZ refers to the minimum cortical area(s) that have to be removed (disconnected) to render the patient seizure free. The surgical planning at any center generally occurs within a multidisciplinary case conference setting and is guided by an analysis of all pertinent data including the general medical and social history and seizure semiology. Detailed analyses of the scalp EEG interictal and ictal patterns, neuropsychological evaluation, and high-resolution MRI with epilepsy protocols are considered mandatory<sup>1</sup>; ancillary tests including positron emission tomography (PET), ictal single-photon emission computed tomography (SPECT), magnetic resonance spectroscopy (MRS), functional MRI (fMRI), and electrical or magnetic source imaging may be optionally employed. This analysis leads to the generation of a reasonable hypothesis (or hypotheses) concerning the underlying etiology, the site(s) of seizure onset, the possible region that needs to be resected or disconnected, that is, the presumed EZ and its relationship to EC. The resources and expertise for noninvasive test evaluation at each center influence the team's level of confidence in this hypothesis and the need for additional information through IEEG. Center biases can exist in the weight assigned to the information from various noninvasive tests

and thus contribute heavily to the decision to proceed with IIEG recordings,<sup>1</sup> and if so, the regions over one or both hemispheres that need to be sampled. Additional ancillary tests may be performed to help minimize the extent of coverage required.

All IIEG electrodes share some common recording features based on physical principles. Being close to or within the neuronal electrical source, the spatial resolution is high and the information is precise. However, in keeping with the solid angle theory,<sup>6</sup> only a small portion of brain tissue can be sampled by each electrode, estimated to be a sphere of about 5-mm radius beyond its boundaries,<sup>7,8</sup> therefore, making IIEG recording “blind” if the electrodes are placed in insufficient numbers, or even a short distance from the focus. This fact underscores the need for a clear hypothesis of the presumed EZ based on all noninvasive data, as erroneous implantation may lead to either withholding resection altogether or resection of inappropriate regions. Furthermore, some epileptic generators may behave as closed fields and require sampling with depth electrodes. The aim, in general, is to place enough electrodes to allow the best possible delineation of cortical areas involved in seizure onset and early propagation, and also to allow for an understanding of functional networks involved in further spread. Additional coverage is required to perform ESM as needed.

The challenges to IIEG are further compounded by the fact that the interpretation of IIEG findings is subjective and often empirical, and that interobserver agreement is poor.<sup>9</sup> Thus, how these interpretations are used to define a proposed surgical resection can also be, to some extent, subjective. The different aspects of interpreting IIEG data will be addressed in detail in a separate ILAE report but are summarized below. Interictal epileptiform discharges (IEDs) and background abnormalities recorded on intraoperative ECoG may be used to tailor some resections.<sup>10–15</sup> ECoG may reveal continuous epileptiform discharges (CEDs), a finding increasingly being considered as a reliable marker of the EZ.<sup>16–20</sup> Capture of the ictal-onset zone is cited as the primary added value by proponents of extraoperative IIEG modalities, although the specific IIEG patterns and the timeframe that characterizes the ictal-onset zone remain to some extent subjective.<sup>9</sup> There are several specific IIEG patterns, such as high-frequency oscillations<sup>21,22</sup> and analyses of epileptic discharges within the conceptual construct of an epileptogenic network<sup>23,24</sup> that are gaining increased attention but currently have insufficient data or experience to be addressed in these recommendations.

The end point of an IIEG exploration may be the following:

- (1) A decision to proceed with resection of the entire EZ (in this context, it is important to be mindful of the ambiguities of IIEG interpretation discussed earlier and to exercise caution in extending the resection to EC);
- (2) A limited resection or ablation of the EZ to preserve EC and minimize postoperative deficits;
- (3) A decision to withhold resection altogether if there is no clear focus identified or the risk of deficit is deemed too high. The proportion of implanted patients who do not undergo resection can reach as much as 35–40%.<sup>25,26</sup> A well-defined hypothesis prior to the IIEG study helps minimize this undesirable and costly end point; or
- (4) Undergoing reimplantation using the same or different IIEG modality<sup>25,27</sup> or following corpus callosotomy,<sup>28</sup> to further clarify ambiguities from the initial implantation. Resections following such multistaged implantations may result in seizure freedom, but their cost-benefit relationship becomes incrementally difficult to justify and they are strongly discouraged as a general strategy.

## GENERAL INDICATIONS

The case conference serves as the main forum where due considerations are given to pragmatic issues that guide IIEG use (Table 1). Use of IIEG purely as an exploratory procedure without a hypothesis, that is, “a fishing expedition with extensive bilateral implantations,” or where the goals are palliative, is strongly discouraged. IIEG is unwarranted when it is not expected to change the surgical plan such as in typical cases of hypothalamic hamartoma or hemispheric syndromes with no hemispheric functions. Cognitive/behavioral disturbances or a medical comorbidity may also represent contraindications for extraoperative IIEG modalities in some patients. The need to obtain the added information must be weighed against the limitations, risks, and costs associated with IIEG studies. Finally, following a full understanding of the risks and benefits of resecting the presumed EZ, the patient (or the family) is empowered to participate in the

**Table 1. Pragmatic considerations leading to a decision to use IIEG**

1. Is there a reasonable hypothesis (or hypotheses) concerning the underlying etiology, the EZ, and its relationship to EC that can lead to resective surgery?
2. Can the “inconclusive” or apparent “divergent” noninvasive information be explained by known limitations of the scalp EEG and functional imaging data?
3. Are there any other noninvasive techniques that could eliminate the need for IIEG?
4. Will the added information obtained through IIEG be likely to change the end point, that is, the resection plan?
5. Is this added information achievable with intraoperative ECoG?
6. Are there medical comorbidities that contraindicate extraoperative IIEG studies?
7. Which of the extraoperative IIEG modalities is best suited?
8. Is the patient/family fully empowered to participate in the team’s decision?

team's decision of whether or not to proceed with the IEEG study.

The decision in any clinical case is strongly influenced by the underlying pathologic substrate. A graded scale of IEEG use ranging from "highly recommended/mandatory," to "optional," to "little use/unwarranted" was recommended by the ILAE Diagnostic Methods Commission and the Pediatric Epilepsy Surgery Task Force.<sup>1</sup> The MRI-negative cohort that may have very restricted or extensive neocortical involvement presents one of the strongest justifications for IEEG.<sup>29</sup> In general, IEEG is more often utilized in MRI-negative extratemporal than temporal lobe foci. The temporal lobe cases are usually related to differentiating mesial from neocortical involvement, or they extend beyond the temporal lobe,<sup>30</sup> or the side of seizure onset in patients with bilateral temporal epilepsy. Evaluation of mesial temporal structures with or without hippocampal sclerosis is a particularly common indication in adults, where bilateral IEEG recordings are used to confirm or refute lateralized-onset hypotheses.<sup>31</sup>

IEEG studies are also useful in some patients with focal cortical dysplasia, where the MRI visible structural abnormality often reflects only a part of the EZ,<sup>32</sup> a scenario more often encountered in type I dysplasia. IEEG is also valuable in patients with MRI features suggestive of "dual" pathology, where the primary lesion is associated with dysplasia, or reveals multiple lesions such as tuberous sclerosis and nodular heterotopias or in hemispheric syndromes such as polymicrogyria<sup>33</sup> with preserved function. The role of IEEG in other specific lesional substrates such as discrete developmental tumors, acquired/low-flow vascular lesions, or Sturge-Weber syndrome is considered optional especially in the absence of MRI evidence of "dual" pathology. Some centers advocate primarily a lesionectomy, whereas others opt for using IEEG to extend the resection beyond the anatomic lesion with hopes of achieving higher rates of seizure freedom.<sup>10-15</sup>

Table 2 summarizes the general indications and scenarios that prompt IEEG use. Inconclusive noninvasive data, where there is ambiguity in the consistent lateralization or precise location and extent of the EZ, is one of the most

common indications. Resolving divergent data occur when noninvasive evaluation reveals discrepancies between clinical, anatomic (if any), neurophysiologic, neuropsychological, and functional imaging data. Adequate sampling of all possible sources is particularly crucial in the context of divergent noninvasive data that is often related to complex patterns of seizure propagation with interaction between multiple regions. It is worth emphasizing that divergence may at times be explained by known limitations of the scalp EEG, neuropsychological evaluations, and functional imaging tests that predispose to false lateralizing or localizing information thereby prompting unnecessary IEEG recording. These limitations are covered in depth by the ILAE diagnostics test utility recommendations.<sup>1</sup> Finally, defining the cortex that is subserving eloquent functions via ESM may be required, since noninvasive tests such as fMRI, magnetoencephalography, transcranial magnetic stimulation, or Wada test cannot always lateralize and localize function unambiguously, a limitation particularly encountered when delineating the extent of language cortex. Some lesions such as focal cortical dysplasia (FCD) type IIb and developmental tumors are generally nonfunctional, whereas other lesions such as polymicrogyria and type I FCD may retain eloquent function<sup>34-36</sup>; atypical representation may occur in malformative substrates even when MRI is negative.<sup>37</sup> Like the recording of IEEG, ESM can be performed either in the intraoperative or extraoperative setting. In one study,<sup>38</sup> extraoperative IEEG was found to have greatest utility for resolving discordant data and inconclusive extratemporal and multilobar EZ.

As a supplement to the primary indications discussed earlier, electrical stimulation of the suspected cortex may be used to provoke manifestations that mimic spontaneous seizures or to provoke afterdischarges at low thresholds to further corroborate the EZ, although the variability of response precludes wide acceptance of this technique.<sup>39</sup> IEEG may also provide information of prognostic value by accurately defining the nature of abnormalities beyond the resection. In specific circumstances, the IEEG recording electrodes can also be used for radiofrequency thermocoagulation to selectively ablate defined targets and serve a therapeutic

**Table 2. General indications for IEEG**

Indication	Clinical scenarios
1. To define the EZ precisely when noninvasive data are inconclusive	Common scenarios include rapidly "generalized" seizures such as those seen in early childhood, differentiating regional versus lobar or multilobar involvement (e.g., temporal vs. temporal plus epilepsy), determining the side of mesial temporal onset, mesial versus neocortical temporal involvement, "dual" temporal lobe pathology, defining deep seated or interhemispheric cortical sources especially those related to occult dysplasia not evident on MRI scans
2. To resolve divergence of noninvasive data pointing to two or more regions	Divergence is not uncommon; scenarios particularly prone include bilateral mesial temporal foci, large lesions such as encephalomalacia, multiple lesions such as those in tuberous sclerosis or nodular heterotopia
3. To map eloquent cortical function precisely	EZ encroaching or involving EC. Unlike acquired tumors or early acquired atrophic/gliotic lesions that tend to displace function, developmental substrates often retain eloquent function and may manifest atypical representations
4. Secondary indications	To further corroborate the EZ or provide information of prognostic value, to selectively ablate active regions using thermocoagulation

role. The scenarios in which this approach is efficacious are still being evaluated.<sup>40–42</sup> Finally, given the privileged access provided to human brain structures, IIEEG may be used under approved research protocols to study the mechanisms underlying normal or abnormal functions.

## MODALITIES FOR IIEEG STUDIES

There are several modalities available to perform IIEEG, based on type of electrodes used and the specific technique employed. Table 3 summarizes the salient features of the types of electrodes used to perform IIEEG recordings. The electrodes may be made of different metals including stainless steel, gold-chromium alloy, nickel-chromium composite, or platinum-iridium composite. Electrodes made of nickel-chromium or platinum-iridium composite are favored because they are nonmagnetic and compatible with MRI, provided adequate safety testing has been performed and local protocols for safe MR scanning with the IIEEG electrodes are in place. Silver and copper electrodes are not used because of their toxic effects. The configurations, sizes, and number of contacts vary with each type of electrode and can be further tailored to suit the clinical needs of individual cases. Special designs such as microcontacts available for research purposes are not addressed in these recommendations.

One of the main factors differentiating various IIEEG modalities is whether the study is done just prior to the resection but in the same intraoperative setting, that is, intra-operative ECoG, or done through an independent implantation procedure with chronic extraoperative monitoring; the main indications for the latter are the need for ictal capture or where intraoperative ESM is not feasible. Scenarios requiring ictal capture include patients with divergent noninvasive data, or with inconclusive noninvasive data in the context of “dual” pathology or multiple lesions such as tuberous sclerosis and nodular heterotopias. In hemispheric syndromes such as polymicrogyria with preserved function, ictal capture through extraoperative IIEEG may be the only means to allow focal/lobar resections instead of a more extensive surgery such as hemispherectomy that may lead to functional deficits.<sup>33</sup> For chronic extraoperative monitoring, the following modalities can be

distinguished: (1) subdural grids, strips, or a combination of subdural grids/strips and depth electrodes can be implanted through an open craniotomy (CEEG); (2) intracerebral depth electrodes can be implanted stereotactically (SEEG) through burr holes; (3) a combination of subdural strips and depth electrodes can be implanted through burr holes employing a hybrid (HEEG) of fluoroscopy and stereotaxy; (4) linear strands of electrodes can be placed through the foramen ovale; or (5) peg electrodes are placed epidurally through twist drill holes or burr holes. There is no single “best” IIEEG modality. Each has unique resource needs, advantages, limitations, and risks that make it more or less suitable in specific clinical scenarios (Table 4).

### Intraoperative ECoG

#### Technique

The IIEEG recording and ESM are done intraoperatively through the craniotomy, prior to, during, and often following resection. A combination of subdural strip/grid and depth electrodes can be used. The subdural electrodes can be slipped under the dura beyond the craniotomy to cover basal or interhemispheric regions. Depth electrodes can be inserted manually between the subdural electrodes to sample deep structures either under direct visual or neuronavigational system guidance. Alternatively, individual wire-tipped “wick” electrode held in place over exposed cortical surface and secured in a frame can be used to record over the exposed hemispheric convexity. The spacing between the wick electrodes can be adjusted, thereby allowing greater flexibility in sampling uneven regions of the convexity cortex. However, wick electrodes cannot be used for interhemispheric or basal foci.

#### Strengths and limitations

A major advantage of ECoG is that it avoids the discomfort, risks and costs of staged implantation and extraoperative IIEEG monitoring, and the need for a second surgical procedure. An added advantage is that recording and ESM mapping can be conducted prior to, periodically during, and at the end of resection to maximize removal of all regions revealing significant abnormality while preserving function.

**Table 3. Types of electrodes for IIEEG studies**

Type	Characteristics
Subdural electrodes	Configured as discs 4–5 mm in diameter and spaced 5–10 mm apart center-to-center. They are embedded in silastic strips (4–8 contacts) or rectangular grids (20–128 contacts). Special shapes for interhemispheric placement
Intracerebral (depth) electrodes	Configured as strands of serial cylindrical contacts (ranging from 4 to 18), spaced 2–10 mm apart, diameter of 1 mm or less, recording areas of 3–5 mm <sup>2</sup> . The electrodes are either flexible with a retractable rigid stylet used for insertion, or semi-rigid
Epidural peg electrodes	Mushroom-shaped single contacts
Wick electrodes	Multiple flexible strands with single recording contact at the tip
Foramen ovale electrodes	Linear strands with 4–6 contacts

Table 4. Modalities for IEEG studies

Modality	Strengths	Limitations	Risk/morbidity	Specific indications
<b>ECoG</b> Intraoperative IEEG using subdural, depth, or wick electrodes placed under direct visualization or guided by neuronavigational systems	No additional invasive procedure, allows maneuvering of placement and periodic recording and ESM during the resection, low resource requirement	Limited temporal sampling and absence of ictal capture, language mapping only if patient is awake, prolonged operative times, effect of anesthesia on EEG and motor mapping thresholds. Wick electrodes cannot sample interhemispheric or basal regions. Limited time for decision making	Minimal risk of bleeding related to electrode insertion. Small incremental risk related to length of anesthesia	Cortical dysplasia, tuberous sclerosis, scalp EEG consistent with CEDs, extraoperative IEEG not feasible
<b>CEEG</b> Extraoperative IEEG using subdural, depth electrodes or their combination implanted through an open craniotomy, often guided by neuronavigational systems	Wide coverage of neocortical gyral surface along with select coverage of deep targets, allows maneuvering of placement during implantation, allows precise ESM of the cortical surface, can be used in infancy	Large craniotomy (especially for grids), limited precision for deep targets, higher morbidity, difficulty for bilateral exploration or in cases being reoperated	Low risk of infection, bleeding, CSF leak, raised ICP, significant discomfort	Extensive unilateral neocortical EZ requiring surface as well as select deep sampling and accurate assessment of EC that may be atypical
<b>SEEG</b> Extraoperative IEEG using intracerebral depth electrodes placed stereotactically through burr holes	Accurate sampling of all deep targets with some coverage of gyral surface, extensive uni- or bilateral implantation, findings can be standardized in a common stereotactic space allowing intersubject comparisons, allows ESM of white matter tracts	Limited coverage of gyral surface, less well suited for exhaustive ESM of the cortical surface (especially mapping atypical representations), only a subset of electrode contacts sample gray matter, cannot be used below age 2–3 years	Little or no discomfort, low infection, bleeding risk	Exploration of all deep targets including mesial temporal, insula, heterotopic nodules, bilateral exploration when indicated
<b>HEEG</b> Combinations of subdural strips and intracerebral depth electrodes placed through burr holes using fluoroscopy and stereotaxy	Accurate sampling of deep targets and selective neocortical convexity, extensive coverage without craniotomies	Limited coverage of neocortical areas further away from site of burr holes; may require additional craniotomies; less suitable for detailed ESM of gyral surface	Little or no discomfort, low infection, bleeding	Distinguishing gyral surface from deep EZ, extensive bilateral exploration when indicated
<b>Epidural peg</b> Extraoperative IEEG using epidural peg electrodes placed through burr holes	Easy to install through twist drill or burr holes bilaterally, satisfactory coverage of neocortical convexity	No sampling of basal or deep structures; no direct recording of the brain; sensitivity of the dura precludes ESM	Low morbidity	Used in conjunction with other modalities to sample contralateral or remote sites
<b>Foramen ovale</b> Extraoperative IEEG using strand electrodes placed through the foramen ovale	Easy to install without skull opening, considered as “semi-invasive”	Limited sampling with poor coverage over anterior hippocampus/amygdala	Low morbidity	Bilateral mid-posterior mesial temporal coverage

The main limitation of ECoG is the time constraint of the recording that generally lasts 20–60 min. It thus records mainly IEDs or CEDs and is unsuitable when ictal data or advanced analyses such as high-frequency oscillations are considered essential for ensuring surgical success. Placement of electrode within specific deep targets is less accurate without stereotactic guidance. Furthermore, for practical reasons ECoG generally uses fewer electrodes compared to CEEG, SEEG, or HEEG and although large areas may be sampled, these are generally recorded sequentially rather than simultaneously, such that interpretation of propagated IEDs and ictal rhythms is limited. Finally, although the effects of anesthesia generally do not impede recording of abnormalities or ESM,<sup>43,44</sup> the effects are unpredictable and may occasionally render the study unhelpful. Recordings performed with the patient awake

maximize the yield but are not feasible in young or uncooperative patients.

#### *Risk/morbidity*

Because ECoG is performed during surgery it carries virtually no risk/morbidity other the small incremental risk related to prolongation of anesthesia. In that sense it may be regarded as the only “noninvasive” IEEG modality available.

#### *Specific indications*

A growing number of centers consider focal CEDs to be reliable markers for the EZ and use ECoG to tailor resections guided by periodic recording until the CEDs are abolished,<sup>16,17,20</sup> thus alleviating the need for ictal capture through extraoperative IEEG. Although typically associated

with dysplastic substrate (especially type II FCD), CEDs may also be evident in patients with tuberous sclerosis, encephaloclastic lesions, and ulegyria.<sup>18,19,45</sup> In some patients, CEDs may be evident on scalp EEG and they help in planning the surgical strategy. Similar considerations apply for patients with specific types of CEDs such as focal continuous spike wave during sleep, or those associated with epilepsy partialis continua.

The utility of traditional IEDs and background abnormalities to tailor resection beyond the boundaries of an anatomic lesion is equivocal.<sup>1</sup> ECoG proponents have claimed improved outcomes after its use compared to lesionectomy alone in a variety of substrates.<sup>13,14</sup> ECoG is considered useful to tailor resection in patients with dual-pathology, for example, MRI-proven mesial temporal sclerosis associated with cortical dysplasia. In contrast, in patients with mesial temporal sclerosis alone, several studies failed to document correlation of ECoG findings with surgical outcome, arguing against its use for tailoring mesial resections.<sup>46,47</sup> Finally, ECoG may be the only option available in cases where medical contraindications or resource limitations preclude the use of extraoperative IEEG.

### Extraoperative IEEG through open craniotomy (CEEG)

#### *Technique*

As with ECoG, CEEG uses subdural grids/strips or a combination of subdural electrodes and depth electrodes that are placed under direct observation following an open craniotomy. Although the location and size of the craniotomy are important for achieving the desired electrode coverage, it should also take the anticipated resection into consideration. Special configuration such as “hockey stick” aid placement along interhemispheric regions and may be designed to record simultaneously from both hemispheres.<sup>48</sup> MRI-generated gyral maps revealing venous/sulcal landmarks and intraoperative neuronavigation facilitate the implantation.

When using combined subdural and depth electrodes, the latter can be placed between or through grids and strips and fixed to the silicone. A splitting or perforation of the grids is frequently required to insert the depth electrode. A brief ECoG recording may be acquired at the end of the implantation to check whether the electrodes work or the abnormalities extend beyond the coverage, so that the electrode positioning can be adjusted. Photographs of the cortex and electrodes taken intraoperatively help define electrode placement, but the exact location can be determined extraoperatively on MRI or high-resolution CT scan co-registered to the MRI.<sup>49</sup>

#### *Strengths and limitations*

The main strength of the CEEG modality is that it allows coverage afforded by both subdural grids/strips and select depth electrodes. Subdural electrodes provide excellent

coverage of large areas of the hemispheric surface, coverage over the convexity is generally easier than interhemispheric or basal cortex. The fixed setting within the silastic sheet allows accurate depiction of the surface distribution of the EZ and its relationship to EC, especially the motor and language cortex on the convexity. Both the subdural and depth electrodes can be used as strategic guides during resection. CEEG can be used safely in young children and is generally well tolerated even in infancy.<sup>50,51</sup>

It must be remembered, however, that subdural electrodes may miss activity from deep epileptogenic sources or closed fields, a limitation overcome by concomitant use of intracerebral depth electrodes placed in select deep targets. The number of depth electrodes implanted during CEEG is in general limited compared to SEEG/HEEG studies, and the electrodes are shorter but the open access enables greater sampling of lesion or cortex compared to white matter. The information from subdural and depth electrodes is generally complementary, depending on the location and extent of the EZ<sup>52,53</sup>; in some patients, epileptic discharges may be evident only on the subdural contacts,<sup>54,55</sup> and in others they may be seen only in the intracerebral depth contacts.<sup>20</sup>

The subdural grid may pose problems in allowing optimal contact over uneven cortical surfaces or avoiding vascular structures. Bilateral grid placements are cumbersome and usually not done because of the large craniotomy required and significant risks of complications.<sup>56</sup> Wrapping all three surfaces of one hemisphere (dorsolateral, basal, and mesial) with grids also increases the risk of venous occlusion and brain swelling. The trajectory of basal or interhemispheric electrodes is difficult to control because irregularities of the adjacent bone or dural adhesions tend to deflect the electrodes from their intended targets. Interhemispheric coverage may be particularly challenging due to bridging veins at the midline, but it is generally still feasible and safe.<sup>48</sup> Furthermore, subdural electrode placement is usually challenging in patients who have undergone prior surgery because the dura is often adherent and difficult to peel. Extradural placement may be an option in such cases although it precludes performing ESM. Alternatively, depth electrodes may be used alone. Finally, CEEG requires a generous craniotomy at the time of implantation and may occasionally have to be extended at the time of resection when all data are analyzed.

#### *Risks/morbidity*

CEEG is generally less well tolerated compared to SEEG/HEEG. Complications including wound infection, cerebrospinal fluid (CSF) leak, intracranial bleeding, raised intracranial pressure, and symptomatic pneumocephalus have all been reported but are rare.<sup>57,58</sup> Depth placements may lead to intracerebral microhemorrhage; subdural electrodes may cause local inflammatory reactions. Prophylactic steroids help minimize the risk of reaction to the implant, but might theoretically reduce seizures and IEDs in some

patients. Permanent neurologic deficit or death associated with implantation is rare. In one series of 198 monitoring sessions on 187 patients, one death and 3 cases of permanent neurologic deficits occurred,<sup>56</sup> and 2 deaths were reported in another series of 71 implanted patients.<sup>59</sup> In the latter study, complication rates correlated with maximal size of grid used, greater number of electrodes, and electrode density per cortical surface implanted.

In a recent review and meta-analysis of 21 studies with a total of 2,542 patients, the reported mean number of electrodes per patient and duration of monitoring varied from 52 to 95, and 5 to 17 days, respectively.<sup>4</sup> Neurologic infections (pooled prevalence 2.3%, 95% CI 1.5–3.1), superficial infections (3.0%, 1.9–4.1), intracranial hemorrhage (4.0%, 3.2–4.8), and elevated intracranial pressure (ICP) (2.4%, 1.5–3.3) were found to be the most common adverse events. Up to 3.5% of patients required additional surgical procedure(s) for management of these adverse events. Increased number of electrodes ( $\geq 67$ ) was found to be independently associated with increased incidence of adverse events (fairly specific to raised ICP).

Specific risks may arise from region-related coverage; for example, placements over the interhemispheric regions may be associated with leg weakness. In a subgroup of patients, the complications may be sufficiently severe to warrant early surgical interventions. Risks are expectedly higher in patients who are reoperated but do not appear to be a significant concern.<sup>60</sup> Bilateral implantations have been associated with an increased risk for the occurrence of complications. In one series, two of the three patients having permanent neurologic deficit after subdural grid implantation had undergone bilateral placement of grid electrodes.<sup>56</sup>

#### *Specific indications*

CEEG is suited for most general indications for IEEG monitoring<sup>2</sup> including in infants and young children.<sup>51</sup> CEEG is specifically indicated when needing evaluation of large areas of the hemispheric surface for accurate topographic mapping of EC along with select deep targets/lesions.<sup>50,61,62</sup> It is particularly well suited for patients with hemispheric polymicrogyria with preserved function or other large ill-defined dysplastic lesions or tubers adjacent to EC, which may have atypical representation and need detailed cortical mapping. Likewise, patients with hippocampal sclerosis and FCD (dual pathology) often benefit from combined electrode use as do those presenting with divergent data in the context of large or deep-seated lesions.

### **Stereotactic intracerebral EEG (SEEG)**

#### *Technique*

The SEEG method uses only intracerebral depth electrodes, but the number of depth electrodes used is much larger compared to CEEG, where use of the depth electrodes is restricted to only a few specific deep targets. The

trajectories of the depth electrodes must be planned thoroughly in a three-dimensional (3D) gadolinium-enhanced MRI dataset to avoid crossing blood vessels; in some centers, however, angiography is still acquired and co-registered with the 3D MRI. Generally 5–18 multicontact electrodes are implanted under general anaesthesia. They are inserted stereotactically through a twist drill hole or burr hole and placed either with a frame or under neuronavigational guidance, and sometimes, robotic assistance. The position of the electrodes is reconstructed using CT superimposed on MRI, or directly visualized on MRI if the electrodes are MRI compatible.

#### *Strengths and limitations*

The main advantage of SEEG is that it can provide an accurate sampling of all cortical areas, not only at the lateral and mesial aspects of the cerebral hemispheres, but also at the bottom of the sulci or deep-seated structures or lesions.<sup>63–65</sup> When electrodes are densely implanted in a particular region, it may be possible to provide a 3D assessment of the epileptogenic network by interpolation, a philosophical objective that is purportedly different from CEEG studies where only a few depth electrodes are used. In the scenarios requiring bilateral implantation, SEEG allows extensive coverage of both hemispheres without performing large craniotomies. A technical advantage compared to CEEG is the capability to remove the electrodes after completion of the SEEG study without a second operative procedure and to plan the craniotomy for resection after all data are analyzed.

SEEG electrodes sample the gyral crowns, but do not provide as extensive a coverage of gyral surfaces as subdural grids and strips. Thus, although ESM is feasible with SEEG, its accuracy is generally more restricted than CEEG, especially for mapping atypical representations of EC. SEEG also allows ESM of white matter tracts that may be of added value in defining motor pathways and planning resection, but precise anatomic coregistration is required to differentiate effects of gray matter stimulation. SEEG recordings can be more difficult to perform in very young children younger than age 2–3 years for technical reasons (i.e., thickness of the skull).

#### *Risks/morbidity*

The morbidity reported using SEEG may vary from 0% to 7.5%, and is related predominantly to hemorrhagic or infectious complications.<sup>66</sup> In this meta-analysis, the pooled prevalence of complications was low (1.3%), with permanent neurologic deficits being 0.6%, a rate similar to that reported following CEEG. Mortality related directly to the procedure is rare but can occur.<sup>67</sup> A few studies reported specifically the risks of SEEG in children; the procedure also appears to be safe in this age group.<sup>26,68</sup>

In one series of 215 SEEG implantations in 211 patients, morbidity related to electrode implantation occurred in 12 procedures (5.6%), with severe permanent deficits from



intracerebral hemorrhage in 2 (1%) patients.<sup>68</sup> Indeed, intracerebral hematomas are the main complications reported, occurring either during or shortly after insertion or immediately after withdrawal of the SEEG electrodes upon completion of invasive monitoring. Recent advances in implantation techniques including acquisition of brain 3D angiography and MRI in frameless and markerless conditions, advanced multimodal planning, and robot-assisted implantation may help in further reducing morbidity.<sup>69</sup>

#### *Specific indications*

As with CEEG use, SEEG can be applied to most general indications for IIEEG. SEEG is best suited to record all deep structures, particularly the amygdala-hippocampal complex, the insula, and subcortical targets such as heterotopic gray matter. When exploration of both hemispheres is indicated, SEEG (or HEEG) is safer than CEEG and becomes the preferred modality.

### **Hybrid extraoperative EEG (HEEG)**

#### *Technique*

As a hybrid between CEEG and SEEG, HEEG allows implantations of subdural strips and depth electrodes, and extensive coverage either unilaterally or bilaterally. Subdural strips are implanted through frontocentral trephine holes under fluoroscopic guidance to cover the cerebral convexity. Using the same trephine holes, an additional number of depth electrodes may be implanted to sample deep targets using a stereotactic head frame. The technique has undergone several modifications in the course of time, and it remains the preferred approach of IIEEG monitoring in several epilepsy centers.<sup>25,52,70–72</sup>

#### *Strengths and limitations*

HEEG allows extensive sampling from the cortical convexity and deep regions, and the removal of the electrodes without a second operative procedure. The limitations are primarily undersampling of the posterior temporobasal and the interhemispheric cortical surfaces, which may not be reached by the subdural strip electrodes. The coverage of the cortical surface on the hemispheric convexity is limited relative to CEEG.

#### *Risks/morbidity*

In one series of 70 bilaterally and symmetrically implanted cases, transient complications occurred in 4.2%, whereas in 1.4% there was possibly permanent slight neurologic deficit due to intracerebral hemorrhage after implantation of an intracerebral electrode.<sup>73</sup> More recently, a study of 163 adults reported overall complications in 8 (4.9%), of whom 5 required treatment or led to neurologic impairment, although no permanent morbidity or mortality was recorded. Infection occurred in 1.2% and hemorrhage in 3.7% of patients.<sup>72</sup>

#### *Specific indications*

The primary indication for HEEG is extensive exploration of the convexity neocortex and deeper regions including cases where bilateral implantations are required in patients with nonlateralizing and/or divergent noninvasive data but in whom there is clinical suspicion of a resectable lateralized focus.<sup>25,53</sup>

### **Foramen ovale IIEEG**

#### *Technique*

This electrode is a multicontact electrode placed under local or mild general anesthesia inferior to the zygoma and medial to the anterior ramus of the mandible in an approach similar to the surgical approach taken to coagulate the Gasserian ganglion for tic douloureux.<sup>74</sup> A hollow-bore needle is placed through the foramen ovale, through which the electrode is threaded so that it comes to lie along the long axis of the hippocampus. These electrodes are usually placed bilaterally.

#### *Strengths and limitations*

The main advantage is that it employs a natural skull opening and is thus considered “semi-invasive.” Foramen ovale recordings are generally technically satisfactory but the sampling is mainly from the middle and posterior hippocampus. A large proportion of discharges seen at the most distal foramen ovale contacts, possibly representing sources in the posterior parahippocampal gyrus, are not seen at the more anterior contacts.<sup>75</sup> As such, they are less accurate in detecting sources in the very anterior portions of the hippocampi or in the amygdalae as compared to the SEEG/HEEG.

#### *Risks/morbidity*

The complication rate for this modality is significantly less than for other extraoperative IIEEG modalities. Still, occasional subarachnoid hemorrhages, infection, and occasional postremoval tic-like pain syndrome have been reported.<sup>76,77</sup>

#### *Specific indications*

The main clinical indication is unclear laterality of a likely mesial temporal seizure focus.<sup>76,77</sup> The approach appears to be gaining converts to its use, and in a recent publication has shown its continued utility in differentiating side of onset of mesial or inferior temporal seizures.

### **Epidural IIEEG**

#### *Technique*

Epidural peg electrodes are placed through a tight-fitting twist drill hole; the base of the electrode sits on top of the exposed skull, whereas the stem penetrates the skull.<sup>78,79</sup> The length of the stem can be varied and made to match the

thickness of the skull where it is being inserted. The tip of the electrode resides in the epidural space overlying the cortex of interest. Because the electrode is limited in the field of recording, multiple electrodes are usually used.

*Strengths and limitations*

The epidural peg modality is less invasive than CEEG and SEEG/H EEG, but limited to sampling the convexity. Furthermore, epidural placement precludes ESM.

*Risks/morbidity*

Although technically it is a fairly easy to insert, there is a significant risk of infection.<sup>80</sup>

*Specific indications*

The modality has no use by itself but occasionally may be employed in conjunction with other invasive approaches to monitor large areas of contralateral brain or sites that are more remote from the site where more invasive electrodes have been used.

**FLOW CHART PROTOCOL**

In an attempt to reconcile various practices and make general recommendations to guide strategy, the recommendations for various modalities are schematically summarized within the framework of a flow chart protocol (Fig. 1) based on their known strengths, limitations, risks, and costs discussed earlier. The decisions generally occur within the context of a multidisciplinary case conference in which all noninvasive data are reviewed. Once the scenarios where IIEEG is unwarranted or contraindicated are excluded, the next key step is deciding the region(s) to be sampled and choosing the modality that is best suited within the constraints of each center’s resources and experience.

Intraoperative ECoG is gaining increasing popularity at many centers worldwide and is not just relegated to resource-poor regions. In those patients where the ECoG study turns out to be uninformative, the electrodes may be implanted for extraoperative IIEEG studies—a flexible cost-



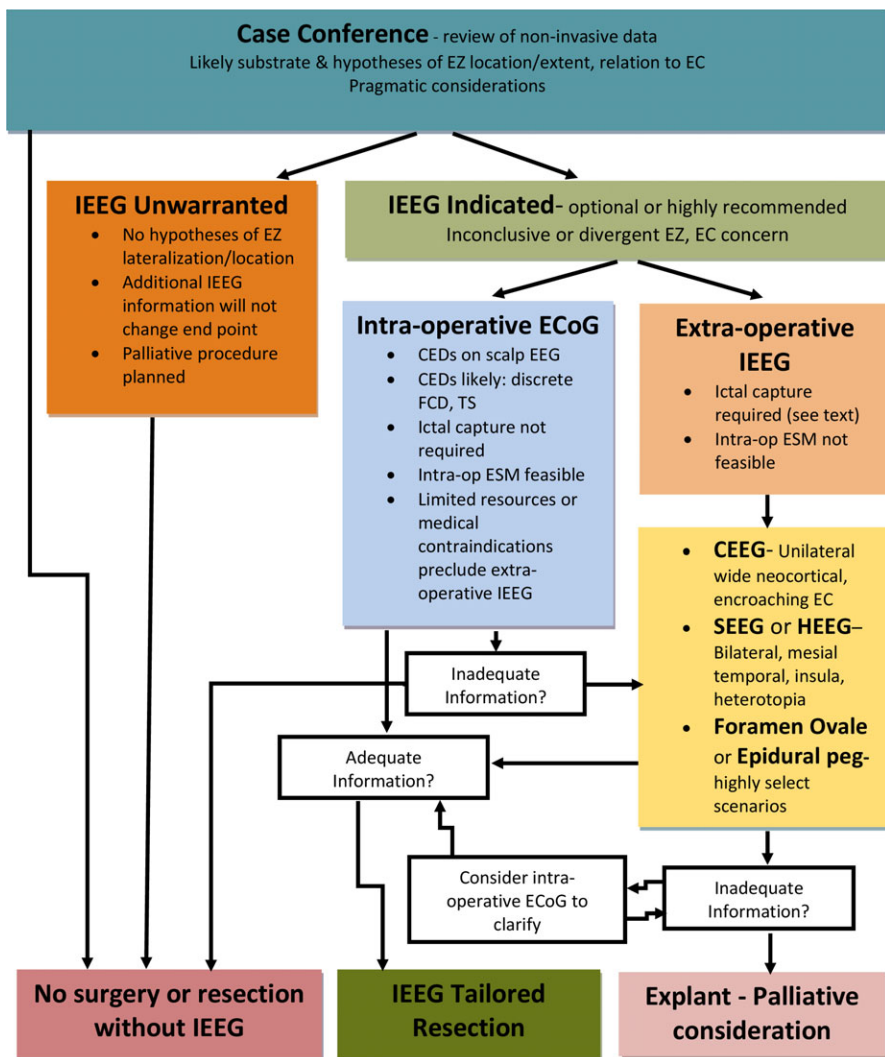

**Figure 1.** Protocol guiding IIEEG strategies. *Epilepsia* © ILAE

effective strategy often well accepted by patients/families. In general, the main choice for extraoperative IEEG is between the CEEG, SEEG, and HEEG modalities; foramen ovale and epidural peg play very specific and restricted roles. Whereas CEEG is better suited for unilateral widespread cortical EZs that require detailed ESM, SEEG and HEEG are better suited for exploration of deep or bilateral regions. The latter two are much better tolerated than CEEG, a factor driving their increasing popularity. Furthermore, an added advantage is that the craniotomy for resection is designed after the surgical plan is finalized, whereas CEEG requires a more generous craniotomy at the time of implantation that may occasionally have to be extended at the time of resection when all data are analyzed.

Finally, IEEG may fail to provide the necessary information and lead to explantation without resection. A continued refinement of surgical candidacy and selection of modality will help minimize this unfortunate and disheartening scenario. Note that the flow chart refrains from depicting the loop representing multistaged implantation IEEG, a strategy discouraged for general application as it diminishes the need for a clear hypothesis prior to the initial implantation and promotes an “exploratory” use of the procedure.

## CONCLUSIONS

The consensus-based recommendations presented herein strive to achieve an optimal balance between perceived efficacy, safety, and incremental cost-benefit. Neither the position of insisting on one particular IEEG modality in all cases nor rejecting its added value altogether in any scenario lends itself to scientific scrutiny or meets the complex needs of various clinical cohorts. Asking the seminal question of when and how the added information from a particular IEEG modality altered the resection from a surgical plan based on noninvasive data alone and how this improved outcome in specific clinical scenarios will be an essential step toward minimizing cultural biases across centers and an important step toward standardization.

## ACKNOWLEDGMENTS

We wish to thank the International League Against Epilepsy (ILAE) and its Diagnostic Commission for support for the Neurophysiology Task Force of meetings.

## DISCLOSURE

None of the authors has any conflict of interest to disclose. We confirm that we have read the Journal's position on issues involved in ethical publication and affirm that this report is consistent with those guidelines.

## REFERENCES

- Jayakar P, Gaillard WD, Tripathi M, et al. Diagnostic test utilization in evaluation for resective epilepsy surgery in children. *Epilepsia*, 57(11):1735–1747, 2016 doi: 10.1111/epi.13515
- Bulacio JC, Jehi L, Wong C, et al. Long-term seizure outcome after resective surgery in patients evaluated with intracranial electrodes. *Epilepsia* 2012;53:1722–1730.
- Wellmer J, von der Groeben F, Klarmann U, et al. Risks and benefits of invasive epilepsy surgery workup with implanted subdural and depth electrodes. *Epilepsia* 2012;53:1322–1332.
- Arya R, Mangano FT, Horn PS, et al. Adverse events related to extraoperative invasive EEG monitoring with subdural grid electrodes: a systematic review and meta-analysis. *Epilepsia* 2013;54:828–839.
- American Academy of Neurology. *Clinical practice guideline process manual*. 2011 Ed. St. Paul, MN. Available at: <http://tools.aan.com/globals/axon/assets/9023.pdf>. Accessed December 10, 2014.
- Gloor P. Contributions of electroencephalography and electrocorticography to the neurosurgical treatment of the epilepsies. *Adv Neurol* 1975;8:59–105.
- Lachaux JP, Rudrauf D, Kahane P. Intracranial EEG and human brain mapping. *J Physiol* 2003;97:613–628.
- von Ellenrieder N, Beltrachini L, Muravchik CH. Electrode and brain modeling in stereo-EEG. *Clin Neurophysiol* 2012;123:1745–1754.
- Singh S, Sandy S, Wiebe S. Ictal onset on intracranial EEG: do we know it when we see it? State of the evidence. *Epilepsia* 2015;56:1629–1638.
- Giulioni M, Rubboli G, Marucci G, et al. Seizure outcome of epilepsy surgery in focal epilepsies associated with temporomesial glioneuronal tumors: lesionectomy compared with tailored resection. *J Neurosurg* 2009;111:1275–1282.
- Chang EF, Christie C, Sullivan JE, et al. Seizure control outcomes after resection of dysembryoplastic neuroepithelial tumor in 50 patients. *J Neurosurg Pediatr* 2010;5:123–130.
- Ogiwara H, Nordli DR, DiPatri AJ, et al. Pediatric epileptogenic gangliogliomas: seizure outcome and surgical results. *J Neurosurg Pediatr* 2010;5:271–276.
- Tripathi M, Garg A, Gaikwad S, et al. Intra-operative electrocorticography in lesional epilepsy. *Epilepsy Res* 2010;89:133–141.
- Gelinas JN, Battison AW, Smith S, et al. Electrocorticography and seizure outcomes in children with lesional epilepsy. *Childs Nerv Syst* 2011;27:381–390.
- Englot DJ, Berger MS, Barbaro NM, et al. Factors associated with seizure freedom in the surgical resection of glioneuronal tumors. *Epilepsia* 2012;53:51–57.
- Palmi A, Gambardella A, Andermann F, et al. Intrinsic epileptogenicity of human dysplastic cortex as suggested by corticography and surgical results. *Ann Neurol* 1995;37:476–487.
- Mohamed AR, Bailey CA, Freeman JL, et al. Intrinsic epileptogenicity of cortical tubers revealed by intracranial EEG monitoring. *Neurology* 2012;79:2249–2257.
- Pascoal T, Paglioli E, Palmi A, et al. Immediate improvement of motor function after epilepsy surgery in congenital hemiparesis. *Epilepsia* 2013;54:e109–e111.
- Schilling LP, Kieling RR, Pascoal TA, et al. Bilateral perisylvian ulegria: an under-recognized, surgically remediable epileptic syndrome. *Epilepsia* 2013;54:1360–1367.
- Harvey AS, Mandelstam SA, Maixner WJ, et al. The surgically remediable syndrome of epilepsy associated with bottom-of-sulcus dysplasia. *Neurology* 2015;84:2021–2028.
- Höller Y, Kutil R, Klaffenböck L, et al. High frequency oscillations in epilepsy and surgical outcome. A meta-analysis. *Front Hum Neurosci* 2015;9:574.
- van't Klooster MA, Leijten FS, Huiskamp G, et al. High frequency oscillations in the intra-operative ECoG to guide epilepsy surgery (“The HFO Trial”): study protocol for a randomized controlled trial. *Trials* 2015;16:422.
- Kahane P, Landré E, Minotti L, et al. The Bancaud and Talairach view on the epileptogenic zone: a working hypothesis. *Epileptic Disord* 2006;8:S16–S26.
- Bartolomei F, Bettus G, Stam CJ, et al. Interictal network properties in mesial temporal lobe epilepsy: a graph theoretical study from intracerebral recordings. *Clin Neurophysiol* 2013;124:2345–2353.

25. Placantonakis DG, Shariff S, Lafaille F, et al. Bilateral intracranial electrodes for lateralizing intractable epilepsy: efficacy, risk, and outcome. *Neurosurgery* 2010;66:274–283.
26. Gonzalez-Martinez J, Mullin J, Bulacio J, et al. Stereoelectroencephalography in children and adolescents with difficult-to-localize refractory focal epilepsy. *Neurosurgery* 2014;75:258–268.
27. Weiner HL, Ferraris N, LaJoie J, et al. Epilepsy surgery for children with tuberous sclerosis complex. *J Child Neurol* 2004;19:687–689.
28. Chen PC, Baumgartner J, Seo JH, et al. Bilateral intracranial EEG with corpus callosotomy may uncover seizure focus in nonlocalizing focal epilepsy. *Seizure* 2015;24:63–69.
29. Jayakar P, Dunoyer C, Dean P, et al. Epilepsy surgery in patients with normal or non-focal MRI scans: integrative strategies offer long-term seizure relief. *Epilepsia* 2008;49:758–764.
30. Kahane P, Barba C, Rheims S, et al. The concept of temporal ‘plus’ epilepsy. *Rev Neurol* 2015;171:267–272.
31. So N, Olivier A, Andermann F, et al. Results of surgical treatment in patients with bitemporal epileptiform abnormalities. *Ann Neurol* 1989;25:432–439.
32. Aubert S, Wendling F, Regis J, et al. Local and remote epileptogenicity in focal cortical dysplasias and neurodevelopmental tumours. *Brain* 2009;132:3072–3086.
33. Wang DD, Knox R, Rolston JD, et al. Surgical management of medically refractory epilepsy in patients with polymicrogyria. *Epilepsia* 2016;57:151–161.
34. Marusic P, Najm IM, Ying Z, et al. Focal cortical dysplasias in eloquent cortex: functional characteristics and correlation with MRI and histopathologic changes. *Epilepsia* 2002;43:27–32.
35. Janszky J, Ebner A, Kruse B, et al. Functional organization of the brain with malformations of cortical development. *Ann Neurol* 2003;53:759–767.
36. Burneo JG, Kuzniecky RI, Bebin M, et al. Cortical reorganization in malformations of cortical development: a magnetoencephalographic study. *Neurology* 2004;63:1818–1824.
37. Gaillard WD, Berl MM, Moore EN, et al. Atypical language in lesional and nonlesional complex partial epilepsy. *Neurology* 2007;69:1761–1771.
38. Brna P, Duchowny M, Jayakar P, et al. The diagnostic utility of intracranial EEG monitoring for epilepsy surgery in children. *Epilepsia* 2015;56:1065–1070.
39. Kovac S, Kahane P, Diehl B. Seizures induced by direct electrical cortical stimulation – mechanisms and clinical considerations. *Clin Neurophysiol* 2014;S1:388–2457.
40. Guénot M, Isnard J, Catenoix H, et al. SEEG-guided RF-thermocoagulation of epileptic foci: a therapeutic alternative for drug-resistant non-operable partial epilepsies. *Adv Tech Stand Neurosurg* 2011;36:61–78.
41. Cossu M, Fuschillo D, Cardinale F, et al. Stereo-EEG-guided radiofrequency thermocoagulations of epileptogenic grey-matter nodular heterotopy. *J Neurol Neurosurg Psychiatry* 2014;85:611–617.
42. Catenoix H, Mauguière F, Montavont A, et al. Seizures outcome after stereoelectroencephalography-guided thermocoagulations in malformations of cortical development poorly accessible to surgical resection. *Neurosurgery* 2015;77:9–14.
43. Breshears JD, Roland JL, Sharma M, et al. Stable and dynamic cortical electrophysiology of induction and emergence with propofol anesthesia. *Proc Natl Acad Sci* 2010;107:21170–21175.
44. Fukui K, Morioka T, Hashiguchi K, et al. Relationship between regional cerebral blood flow and electrocorticographic activities under sevoflurane and isoflurane anesthesia. *J Clin Neurophysiol* 2010;27:110–115.
45. Turkdogan D, Jayakar P, Duchowny M, et al. Subdural EEG patterns in children with Taylor-type cortical dysplasia: comparison with nondysplastic lesions. *J Clin Neurophysiol* 2005;22:37–42.
46. Tran TA, Spencer SS, Marks D, et al. Significance of spikes recorded on electrocorticography in nonlesional medial temporal lobe epilepsy. *Ann Neurol* 1995;38:763–770.
47. Kanazawa O, Blume WT, Girvin JP. Significance of spikes at temporal lobe electrocorticography. *Epilepsia* 1996;37:50–55.
48. Bekelis K, Radwan TA, Desai A, et al. Subdural interhemispheric grid electrodes for intracranial epilepsy monitoring: feasibility, safety, and utility: clinical article. *J Neurosurg* 2012;117:1182–1188.
49. Serra C, Huppertz HJ, Kockro RA, et al. Rapid and accurate anatomical localization of implanted subdural electrodes in a virtual reality environment. *Cent Eur Neurosurg* 2013;74:175–182.
50. Wyllie E, Luders H, Morris HH, et al. Subdural electrodes in the evaluation for epilepsy surgery in children and adults. *Neuropediatrics* 1988;19:80–86.
51. Taussig D, Dorfmueller G, Fohlen M, et al. Invasive explorations in children younger than 3 years. *Seizure* 2012;21:631–638.
52. Spencer SS, Spencer DD, Williamson PD, et al. Combined depth and subdural electrode investigation in uncontrolled epilepsy. *Neurology* 1990;40:74–79.
53. Brekelmans GJ, van Emde Boas W, Velis DN, et al. Comparison of combined versus subdural or intracerebral electrodes alone in presurgical focus localization. *Epilepsia* 1998;39:1290–1301.
54. Madhavan D, Weiner HL, Carlson C, et al. Local epileptogenic networks in tuberous sclerosis complex: a case review. *Epilepsy Behav* 2007;11:140–146.
55. Major P, Rakowski S, Simon MV, et al. Are cortical tubers epileptogenic? Evidence from electrocorticography. *Epilepsia* 2009;50:147–154.
56. Hamer HM, Morris HH, Mascha EJ, et al. Complications of invasive video-EEG monitoring with subdural grid electrodes. *Neurology* 2002;58:97–103.
57. Burneo JG, Steven DA, McLachlan RS, et al. Morbidity associated with the use of intracranial electrodes for epilepsy surgery. *Can J Neurol Sci* 2006;33:223–227.
58. Vale FL, Pollock G, Dionisio J, et al. Outcome and complications of chronically implanted subdural electrodes for the treatment of medically resistant epilepsy. *Clin Neurol Neurosurg* 2013;115:985–990.
59. Wong CH, Birkett J, Byth K, et al. Risk factors for complications during intracranial electrode recording in presurgical evaluation of drug resistant partial epilepsy. *Acta Neurochir (Wien)* 2009;151:37–50.
60. Vadera S, Jehi L, Gonzalez-Martinez J, et al. Safety and long term seizure free outcomes of subdural grid placement in patients with a history of prior craniotomy. *Neurosurgery* 2013;73:395–400.
61. Nespeca M, Wyllie E, Luders H, et al. EEG recording and functional localization studies with subdural electrodes in infants and young children. *J Epilepsy* 1990;3:107–124.
62. Pieper T, Kudernatsch M, Kessler S, et al. Invasive pre-surgical epilepsy diagnostics in children: the advantage of depth electrodes combined with subdural grids in the evaluation of focal cortical dysplastic lesions. *Neuropediatrics* 2011;42:S10.
63. Munari C, Bancaud J. The role of stereo-electro-encephalography (SEEG) in the evaluation of partial epileptic patients. In Porter RJ, Morselli PL (Eds) *The epilepsies*. London: Butterworths, 1987:267–306.
64. Kahane P, Minotti L, Hoffmann D, et al. Invasive EEG in the definition of the seizure onset zone: depth electrodes. In Rosenow F, Lüders HO (Eds) *Handbook of clinical neurophysiology, Vol. 3. Presurgical assessment of the epilepsies with clinical neurophysiology and functional imaging*. Amsterdam: Elsevier BV, 2004:109–133.
65. Kahane P, Dubeau F. Intracerebral depth electrodes electroencephalography (stereoelectroencephalography). In Ebersole JS, Husain AM, Nordli DR (Eds) *Current practice of clinical electroencephalography*. 4th Ed. Philadelphia, PA: Wolters Kluwer Health, 2014:393–441.
66. Mullin JP, Shriver M, Alomar S, et al. Is SEEG safe? A systematic review and meta-analysis of stereo-electroencephalography-related complications. *Epilepsia* 2016;57:386–401.
67. Serletis D, Bulacio J, Bingaman W, et al. The stereotactic approach for mapping epileptic networks: a prospective study of 200 patients. *J Neurosurg* 2014;121:1239–1246.
68. Cossu M, Cardinale F, Colombo N, et al. Stereoelectroencephalography in the presurgical evaluation of children with drug-resistant focal epilepsy. *J Neurosurg* 2005;103(Suppl. 4):333–343.
69. Cardinale F, Cossu M, Castana L, et al. Stereoelectroencephalography: surgical methodology, safety, and stereotactic application accuracy in 500 procedures. *Neurosurgery* 2013;72:353–366.
70. van Veelen CW, Debets RM, van Huffelen AC, et al. Combined use of subdural and intracerebral electrodes in preoperative evaluation of epilepsy. *Neurosurgery* 1990;26:93–101.
71. Guerrini R, Scerrati M, Rubboli G, et al. Overview of presurgical assessment and surgical treatment of epilepsy from the Italian League Against Epilepsy. *Epilepsia* 2013;54(Suppl. 7):35–48.

72. Mathon B, Clemenceau S, Hasboun D, et al. Safety profile of intracranial electrode implantation for video-EEG recordings in drug-resistant focal epilepsy. *J Neurol* 2015;262:2699–2712.
73. van Veelen CW, Debets RM. Functional neurosurgery in the treatment of epilepsy in The Netherlands. Aspects of presurgical evaluation and the contribution of subdural and stereotactically implanted depth electrodes in the Dutch Workgroup for Functional Surgery. *Acta Neurochir (Wien)* 1993;124:7–10.
74. Wieser HG, Elger CE, Stodieck SRG. The foramen ovale electrode: a new recording method for the preoperative evaluation of patients suffering from mesio-basal temporal lobe epilepsy. *Electroencephalogr Clin Neurophysiol* 1985;61:314–322.
75. Fernández Torre JL, Alarcón G, Binnie CD, et al. Comparison of sphenoidal, foramen ovale and anterior temporal placements for detecting interictal epileptiform discharges in presurgical assessment for temporal lobe epilepsy. *Clin Neurophysiol* 1999;110:895–904.
76. Wieser HG, Schindler K. Foramen ovale and epidural electrodes in the definition of the epileptogenic zone. In Lüders HO (Ed) *Textbook of epilepsy surgery, Chapter 71*. London: Informa Healthcare, 2008: 629–640.
77. Sheth SA, Aronson JP, Shafi MM, et al. Utility of foramen ovale electrode in mesial temporal lobe epilepsy. *Epilepsia* 2014;55:713–724.
78. Barnett GH, Burgess RC, Awad IA, et al. Epidural pegs electrodes for the presurgical evaluation of intractable epilepsy. *Neurosurgery* 1990;27:113–115.
79. Awad IA, Assirati JA Jr, Burgess R, et al. A new class of electrodes of “intermediate invasiveness”: preliminary experience with epidural pegs and foramen ovale electrodes in the mapping of seizure foci. *Neurol Res* 1991;13:117–183.
80. Schüler P, Stefan H, Neubauer U, et al. Foramen-Ovale und subduralen Streifen Elektroden zur präoperativen Epilepsiediagnostik. 36th Annual Meeting German EEG Society. Celle, 1991:152.