SPECIAL REPORT

The clinicopathologic spectrum of focal cortical dysplasias: A consensus classification proposed by an ad hoc Task Force of the ILAE Diagnostic Methods Commission¹

*²Ingmar Blümcke, †Maria Thom, ‡Eleonora Aronica, §Dawna D. Armstrong, ¶Harry V. Vinters, #Andre Palmini, **Thomas S. Jacques, ††Giuliano Avanzini, ‡‡A. James Barkovich, §§Giorgio Battaglia, ¶¶Albert Becker, ##Carlos Cepeda, ***³Fernando Cendes, †††Nadia Colombo, ‡‡‡Peter Crino, §§§J. Helen Cross, ¶¶¶Olivier Delalande, ###François Dubeau, ****John Duncan, ††††Renzo Guerrini, ‡‡‡‡Philippe Kahane, §§§§Gary Mathern, ¶¶¶¶Imad Najm, ####Çiğdem Özkara, ****Charles Raybaud, †††††Alfonso Represa, ‡‡‡‡\$teven N. Roper, §§§§§Noriko Salamon, ¶¶¶¶Andreas Schulze-Bonhage, #####Laura Tassi, ******Annamaria Vezzani, and ††Roberto Spreafico

*Department of Neuropathology, University Hospital Erlangen, Erlangen, Germany; †Department of Neuropathology, Institute of Neurology, University College London, London, United Kingdom; Department of (Neuro)Pathology, Academic Medisch Centrum, University of Amsterdam and Stichting Epilepsie Instellingen Nederland, Heemstede, The Netherlands; §Formerly Baylor College of Medicine and Texas Children's Hospital, Houston, Texas, U.S.A.; ¶Departments of Pathology and Laboratory Medicine (Neuropathology) and Neurology, UCLA Medical Center and David Geffen School of Medicine at UCLA, Los Angeles, California, U.S.A.; #Servico de Neurologia, Hospital Sao Lucas da Pontifica Universidade Catolica do Rio Grande do Sul, Porto Alegre, Brazil; **UCL-Institute of Child Health and Great Ormond Street Hospital NHS Trust, London, United Kingdom; ††Department of Epilepsy Clinic and Experimental Neurophysiology, IRCCS Foundation Neurological Institute "Carlo Besta," Milan, Italy; ‡‡Department of Neuroradiology, University of California at San Francisco, San Francisco, California, U.S.A.; §§Molecular Neuroanatomy and Pathogenesis Unit, IRCCS Foundation Neurological Institute "Carlo Besta," Milan, Italy; ¶¶Department of Neuropathology, University Hospital Bonn, Bonn, Germany; ##IDDRC, Semel Institute, UCLA Medical Center, Los Angeles, California, U.S.A.; ***Department of Neurology, University of Campinas, Campinas, Brazil; †††Department of Neuroradiology, Ospedale Niguarda, Milan, Italy; ##PENN Epilepsy Center, University of Pennsylvania, Philadelphia, Pennsylvania, U.S.A.; §§§The Prince of Wales's Chair of Childhood Epilepsy, UCL-Institute of Child Health, Great Ormond Street Hospital for Children and National Centre for Young People with Epilepsy, London, United Kingdom; ¶¶¶Fondation Ophthalmologique Rothschild, Service de Neurochirurgie Pediatrique, Paris, France; ###Montreal Neurological Institute, McGill University, Montreal, Quebec, Canada; ****Department of Clinical and Experimental Epilepsy, Institute of Neurology, University College London, London, United Kingdom; ††††Pediatric Neurology Unit and Laboratories, Children's Hospital A. Meyer, University of Florence, Firenze, Italy; ####Neurology Department and INSERM U836, Grenoble University Hospital, Grenoble, France; §§§§Departments of Neurosurgery, Psychiatry and Behavioral Science, David Geffen School of Medicine at UCLA, Los Angeles, California, U.S.A.; ¶¶¶¶Cleveland Clinic, Neurological Institute, Epilepsy Center, Cleveland, Ohio, U.S.A.; ####Department of Neurology, Cerrahpasa Medical Faculty, Istanbul University, Istanbul, Turkey; *****Division of Neuroradiology, Department of Diagnostic Imaging, Hospital for Sick Children, Toronto, Ontario, Canada; ††††††INMED, INSERM U901, Université de la Méditerranée, Marseille, France; ‡‡‡‡‡Department of Neurosurgery, University of Florida, Gainsville, Florida, U.S.A.; §§§§§Department of Radiology, Section of Neuroradiology, David Geffen School of Medicine at University of California Los Angeles, Los Angeles, California, U.S.A.; ¶¶¶¶¶Epilepsy Centre, University Hospital, Freiburg, Germany; ######Epilepsy Surgery Center, Ospedale Niguarda, Milan, Italy; and ******Department of Neuroscience, Mario Negri Institute for Pharmacological Research, Milan, Italy

SUMMARY

<u>Purpose:</u> Focal cortical dysplasias (FCD) are localized regions of malformed cerebral cortex and are very frequently associated with epilepsy in both children and

adults. A broad spectrum of histopathology has been included in the diagnosis of FCD. An ILAE task force proposes an international consensus classification system to better characterize specific clinicopathological FCD entities.

¹All authors were members of the ILAE Task Force of the Diagnostic Methods Commission, with the exception of DDA and FC.

²Chair of the ILAE Task Force.

³Chair of the ILAE Commission.

Address correspondence to Ingmar Blümcke, Department of Neuropathology, University Hospital Erlangen, Schwabachanlage 6, DE - 91054 Erlangen, Germany. E-mail: ingmar.bluemcke@uk-erlangen.de

Wiley Periodicals, Inc. © 2010 International League Against Epilepsy

158

Accepted September 9, 2010; Early View publication November 10, 2010.

<u>Methods</u>: Thirty-two Task Force members have reevaluated available data on electroclinical presentation, imaging, neuropathological examination of surgical specimens as well as postsurgical outcome.

Key Findings: The ILAE Task Force proposes a threetiered classification system. FCD Type I refers to isolated lesions, which present either as radial (FCD Type Ia) or tangential (FCD Type Ib) dyslamination of the neocortex, microscopically identified in one or multiple lobes. FCD Type II is an isolated lesion characterized by cortical dyslamination and dysmorphic neurons without (Type IIa) or with balloon cells (Type IIb). Hence, the major change since a prior classification represents the introduction of FCD Type III, which occurs in combination with hippocampal sclerosis (FCD Type IIIa), or with epilepsy-associated tumors (FCD Type IIIb). FCD Type IIIc is found adjacent to vascular malformations, whereas FCD Type IIId can be diagnosed in association with epileptogenic lesions acquired in early life (i.e., traumatic injury, ischemic injury or encephalitis).

Significance: This three-tiered classification system will be an important basis to evaluate imaging, electroclinical features, and postsurgical seizure control as well as to explore underlying molecular pathomechanisms in FCD. KEY WORDS: Epilepsy, Seizures, Hippocampal sclerosis, Cortical dysplasia, Neuropathology.

Focal cortical dysplasias (FCDs) were first described in detail by Taylor et al. (1971). They reported on 10 patients with drug-resistant epilepsy who underwent surgical resection (Taylor et al., 1971). Microscopic examination revealed a peculiar histopathology including cortical disorganization, large bizarre neurons, and, in half of the patients, balloon cells. Since then, the term "FCD" has been widely used for a large spectrum of lesions comprising cortical dyslamination, cytoarchitectural lesions, and underlying abnormalities of white matter (Palmini et al., 2004). With ongoing advances in presurgical neuroimaging techniques, more subtle cortical abnormalities can be identified as potential epileptogenic foci. Following surgery, there is often the expectation that the reporting pathologist will identify a corresponding distinct abnormality rather than give a negative report such as "non-specific minor changes or within normal limits." The pathologist should be able to provide robust and consistent objective criteria for any cortical abnormality with findings that are reproducible and reliable between laboratories. An ad hoc ILAE Task Force (created under the Commissions of Therapeutic Strategies and Pediatrics with follow up in the Commission of Diagnostic Methods) has made an attempt, therefore, to review available literature on clinical presentation, imaging findings, and histopathologic features of distinct clinicopathologic FCD variants and propose a refined clinicopathologic classification system. It is the sincere expectation of our group that this first international consensus classification will be helpful for clinical practice as well as motivating further research strategies to improve our clinical/imaging/histologic and genetic understanding of FCDs.

PREVIOUS CLASSIFICATION SYSTEMS OF FCDS

During the last 15 years, different FCD classifications have been introduced. A neuropathologic grading system was proposed (Mischel et al., 1995), which described the spectrum of histopathologic abnormalities in a series of 77 surgical specimens, that is, balloon cells, neuronal cytomegaly, neuronal heterotopia, polymicrogyria, marginal heterotopia, neurons in the molecular layer, heterotopic white matter neurons, and cortical disorganization. In many epilepsy centers, the epileptogenic lesion is diagnosed only by magnetic resonance imaging (MRI) analysis (Barkovich et al., 2005), but yet, there are no highly sensitive imaging parameters available that can reliably differentiate among FCD subtypes. The classification system of a previous working group report is now widely used (Palmini et al., 2004). By this scheme, FCDs can be histopathologically distinguished into Type I and Type II. FCD Type IA referred to architectural disturbances of cortical lamination, and FCD Type IB included also cytoarchitectural abnormalities, that is, hypertrophic (not dysmorphic, see terminology issues below) pyramidal neurons outside layer 5. Dysmorphic neurons are the histopathologic hallmark of FCD Type IIA. Microscopic identification of dysmorphic neurons and eosinophilic balloon cells specifies FCD Type IIB.

CLINICORADIOLOGIC AND PATHOLOGIC PRESENTATION OF FCDs

FCDs can be located in any part of the cortex. They have variable size and location, and may also affect multiple lobes. FCD Type II is more frequently encountered in extratemporal areas, particularly in the frontal lobe. Unless the area of FCD is large, patients do not have severe neurologic deficits and the main clinical manifestation is epilepsy. Seizures can start at any age (but usually start during early childhood) and are often drug resistant. Seizure semiology depends on the location of the lesion, and patients with both Type I and Type II dysplasias generally present high seizure frequency (Tassi et al., 2002, 2010). They can also exhibit behavioral disturbances, especially those with early onset epilepsy, and whether this occurs more frequently for FCD involving the temporal lobe remains an important issue. The presence of focal, rhythmic epileptiform discharges is the most characteristic feature of the scalp electroencephalography

(EEG) in patients with FCD, frequently showing spatial correlation with the lesion (Gambardella et al., 1996). First, by means of electrocorticography (ECoG) and then with intracerebral recordings, intrinsic epileptogenicity of dysplastic tissue has been demonstrated, particularly in FCD Type II with evidence of a peculiar interictal activity never observed in other forms of MCD (Palmini et al., 1995; Chassoux et al., 2000). In contrast, inconsistencies in the clinical presentation of patients with FCD Type I most likely result from the difficulty to classify them accurately by microscopic inspection (Chamberlain et al., 2009).

The neuroimaging characteristics of FCDs are a very important component of the clinical assessment (Barkovich et al., 2005; Colombo et al., 2009; Lerner et al., 2009). Among reported findings are increased cortical thickness, blurring of the cortical-white matter junction, increased signal on T2-weighted images, a radially oriented linear or conical transmantle stripe of T₂ hyperintensity, cortical thinning, and localized brain atrophy. Unfortunately, none of these signs are consistent or completely reliable. For instance, in the immature and unmyelinated brain, increased T₂ signal, localized or transmantle, is difficult to identify, as is the cortical-white matter junction blurring: cortical-white matter junction MR blurring is a normal finding during the postnatal stage of brain maturation (Barkovich et al., 1988). Incomplete myelination can also give the appearance of cortical thickening on T2-fluid-attenuated inversion recover (FLAIR) and T₁-weighted images, as partially myelinated white matter becomes transiently isointense to cortex. As recently discussed (Colombo et al., 2009), it seems essential to study the brain with true T_{2} weighted images as well as T₁-weighted and T₂-FLAIR images. Beyond these limitations of imaging, published data suggest that patients who are diagnosed histopathologically with the same FCD subtype (according to Palmini's classification system) have different imaging characteristics (Krsek et al., 2008; Lerner et al., 2009). This makes no physical sense, as entities with identical histology should have identical imaging characteristics. In view of the recently described difficulty in reliably diagnosing FCD pathology, especially when mild (Chamberlain et al., 2009), it seems that imaging variability reflects inconsistent histologic diagnoses, likely combined with the fact that different entities have been included together in a single histologic category in the past. We hope that this new classification will allow more consistent histologic–MRI correlations and that better MRI interpretations will guide better management.

The new "FCD classification system" also takes into account insights from experimental neurodevelopmental studies (Battaglia et al., 2009), that is, sustained plasticity and neurogenesis in the postnatal brain, which is compromised by various pathogenic conditions (Coras et al., 2010). Similarly, the "dysmature cerebral developmental hypothesis" suggested that there is partial failure in later phases of cortical development that might explain the distinctive histopathology of CD and that local interactions of dysmature cells with normal postnatal neurons promote seizures (Cepeda et al., 2006). We propose a three-tiered classification system (Table 1) distinguishing isolated FCDs (FCD Types I and II) from variants associated with other (potentially) epileptogenic lesions (FCD Type III). We propose in addition that mild forms of cortical malformations (mMCDs) should be included in the classification, although their clinical impact will need further clarification (see below). Notwithstanding, any classification system using histopathologic examination will rely on sufficient and representative surgical tissue as well as standardized laboratory protocols (see Supporting Information).

FOCAL CORTICAL DYSPLASIA TYPE I

Definition: Focal cortical dysplasia Type I is a malformation presenting with abnormal cortical layering, either

(FCD Types 1 and 11) from those associated with another principal lesion (FCD Type 11).			
Focal cortical dysplasia with abnormal radial cortical lamination (FCD Type la)	Focal cortical dysplasia with abnormal tangential cortical lamination (FCD Type Ib)	Focal cortical dysplasia with abnormal radial and tangential cortical lamination (FCD Type Ic)	
Focal cortical dysplasia with dysmorphic neurons (FCD Type IIa)		Focal cortical dysplasia with dysmorphic neurons and balloon cells (FCD Type IIb)	
Cortical lamination abnormalities in the temporal lobe associated with hippocampal sclerosis (FCD Type IIIa)	Cortical lamination abnormalities adjacent to a glial or glioneuronal tumor (FCD Type IIIb)	Cortical lamination abnormalities adjacent to vascular malformation (FCD Type IIIc)	Cortical lamination abnormalities adjacent to any other lesion acquired during early life, e.g., trauma, ischemic injury, encephalitis (FCD Type IIId)
	Focal cortical dysplasia with abnormal radial cortical lamination (FCD Type la) Focal cortical dysplasia with dys (FCD Type lla) Cortical lamination abnormalities in the temporal lobe associated with hippocampal sclerosis	Focal cortical dysplasia with abnormal radial cortical lamination (FCD Type la)Focal cortical dysplasia with abnormal tangential cortical lamination (FCD Type lb)Focal cortical dysplasia with dysmorphic neurons (FCD Type lla)Cortical lamination abnormalities in the temporal lobe associated with hippocampal sclerosis	Focal cortical dysplasia with abnormal radial cortical lamination (FCD Type la) Focal cortical dysplasia with abnormal tangential cortical lamination (FCD Type lb) Focal cortical dysplasia with a cortical lamination (FCD Type lb) Focal cortical dysplasia with dysmorphic neurons (FCD Type lla) Focal cortical dysplasia with dysmorphic neurons Cortical lamination abnormalities in the temporal lobe associated with hippocampal sclerosis Cortical lamination a glial or glioneuronal tumor (FCD Type Ilb) Cortical lamination abnormalities adjacent to vascular malformation (FCD Type Illb)

 Table 1. The three-tiered ILAE classification system of focal cortical dysplasia (FCD) distinguishes isolated forms

 (FCD Types I and II) from those associated with another principal lesion (FCD Type III).

FCD Type III (not otherwise specified, NOS): if clinically/radiologically suspected principal lesion is not available for microscopic inspection. Please note that the rare association between FCD Types IIa and IIb with hippocampal sclerosis, tumors, or vascular malformations should not be classified as FCD Type III variant. compromising radial migration and maturation of neurons (FCD Type Ia) or the six-layered tangential composition of the neocortex (FCD Type Ib). The combination of both variants will be classified as FCD Type Ic.

Focal cortical dysplasia with abnormal radial cortical lamination (FCD Type Ia)

Histopathologic findings

This variant is characterized by abundant microcolumnar organization (most prominent within layer 3). A "microcolumn" is defined by more than eight neurons aligned in a vertical direction (Fig. 1), if (1) the section is cut perpendicular to the pial surface; (2) a 4- μ m thin paraffin embedded section is used, (3) NeuN immunohistochemistry is applied, and (4) aligned neurons present with a small diameter and cell size of $<250 \ \mu m^2$ (Hildebrandt et al., 2005). Microcolumns resemble ontogenetic columns described during normal cortical development (Rakic, 1988). They can be also seen at lower frequency and with fewer neurons in nonepileptic brain samples, as well as in the vicinity of other principal lesions (see below). The border toward white matter is usually less sharply demarcated due to increased numbers of heterotopic neurons. Cellular abnormalities can be encountered in this variant, and include (1) immature small diameter neurons or (2) hypertrophic pyramidal neurons outside layer 5. The diagnosis of FCD Type I variants will need particular attention, however, when studying agranular or dysgranular areas of the temporopolar lobe (Ding et al., 2009).

Focal cortical dysplasia with abnormal tangential cortical lamination (FCD Type Ib)

Histopathologic findings

Failure to establish a six-layered tangential composition of the isocortex is a hallmark of this variant (and should, therefore, always be used with caution in non-six-layered allo- or proisocortical areas). The entire neocortical architecture may be affected (Fig. 2A) without any recognizable layering (with the exception of layer 1). Other subtypes are restricted to abnormal layering of layer 2, layer 4, or both. Layer 2 can be either missing or is significantly depleted of the characteristic population of small pyramidal neurons. This pattern results in a blurred demarcation between layers 1 and 2, as well as between layers 2 and 3, whose boundaries are very well defined in nonepileptic controls. Layer 4 can also be missing (Fig. 2C) or is obscured and less distinguishable from layers 3 and 5. The border with white matter is usually less sharply demarcated due to increased neuronal cells. Cellular abnormalities can be encountered in this variant, and include (1) immature neurons with a small diameter or (2) hypertrophic pyramidal neurons outside layer 5 or (3) normal neurons with disoriented dendrites. These observations and other cellular alterations requiring sophisticated neuroanatomic techniques are not mandatory, however, to establish the diagnosis of FCD Type I variants.

Focal cortical dysplasia with abnormal radial and tangential cortical lamination (FCD Type Ic)

This variant refers to those isolated lesions, in which histopathologic inspection reveals both abnormal radial and

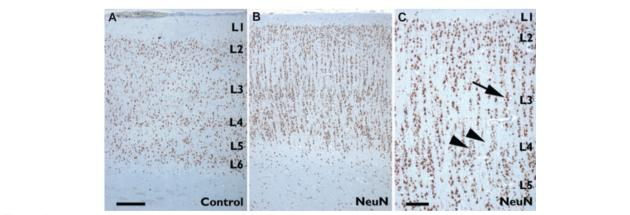

Figure I.

Histopathologic findings in FCD Type Ia (abnormal radial lamination and abundant microcolumns). Eleven-year-old girl with a 10-year history of drug-resistant seizures. (**A**) Normal appearing neocortex adjacent to the lesion shown in **B** and **C**. Selective labeling of neuronal cell bodies using antibodies directed against NeuN reveals a characteristic layering of the human isocortex (L1–L6). Scale bar = 500 μ m, applies also to **B**. (**B**) Distinct microcolumnar arrangements of small diameter neurons can be detected in FCD Type Ia, when surgical specimen is cut perfectly perpendicular to the pial surface and 4- μ m paraffin embedded sections were used. MRI showed smaller cortical (parietooccipitotemporal) lobes in affected versus nonaffected hemispheres (Blumcke et al., 2010). High magnification in **C** reveals abundant microcolumns, which are composed of more than eight neurons (arrow). In addition, layer 4 is less clearly visible (arrowheads). Scale bar = 200 μ m. *Epilepsia* (**C** ILAE

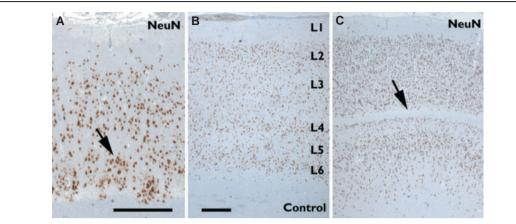

Figure 2.

Histopathologic findings in FCD Type Ib (abnormal tangential layer composition). (**A**) Three-year-old girl with drug-resistant epilepsy originating from the left parietooccipital lobe. The cortex is thin (hypoplastic) and no layering can be detected. NeuN immunoreactivity. MRI showed a smaller cortical region. Scale bar = 500 μ m. (**B**) NeuN immunoreactivity in a surgical case showing normal layer formation (L1–L6) with a sharp boundary between cortex and white matter (same image as Fig. 1A). Four micrometers of paraffinembedded section with hematoxylin counterstaining. Scale bar = 500 μ m, applies also to **C**. (**C**) Twenty-three-year-old male patient with drug-resistant focal epilepsy since birth and a hyperintense MRI signal at the parietooccipital region. Note complete loss of layer 4 (arrow). In addition, there is no distinction between supragranular layers L2 and L3. The border toward the white matter is blurred. *Epilepsia* (**C**) ILAE

tangential cortical lamination. Histopathologic hallmarks are identical to those specified in Histopathologic findings. This FCD variant is diagnosed only as an isolated lesion and not in combination with any other pathology. It has to be clarified in the future, however, whether such lesions occur within patients with more widespread abnormalities linked to mental retardation and/or multiple congenital abnormality syndromes.

Electroclinical and imaging findings

A recent series studied 215 consecutive patients with proven histopathologic diagnosis of Type I FCD (according to Palmini's classification system) and specifically compared electroclinical and imaging findings as well as postsurgical outcome when FCDs occurred isolated or associated with hippocampal sclerosis and tumors (Tassi et al., 2010). Significant differences were found between both FCD cohorts. Isolated FCDs were observed in 31% of this series and characterized by more frequent seizures, negative MRI, multilobar involvement, as well as worse postsurgical seizure control (46% Engel class I). In contrast, associated FCD Type I patients presented with a similar clinical phenotype than those epilepsy patients with HS or with tumors alone (most frequently with temporal lobe involvement).

Further studies using cohorts of isolated FCD Type I variants are required to characterize reliable presurgical MRI signal changes. A recent series examined 18 children (mean age at surgery was 7.6 years) with multilobar FCD Type I and severe drug-resistant seizures (Blumcke et al., 2010). Significantly reduced "hypoplastic" volumes of

affected compared to the nonaffected hemispheres were correlated with the occurrence of microcolumns suggesting severe developmental disturbances (and/or retardation) in isolated FCD variants (FCD Type Ia according to the new classification system). The use of diffusion imaging, voxel-based analysis, and measures of blurring of graywhite matter transition may also identify significant abnormalities. A more routine use of high-field MRI scanners and new MRI contrasts as well as [18F]-fluorodeoxyglucose positron-emission tomography (FDG-PET)/MRI coregistration will enhance sensitivity and specificity (Salamon et al., 2008). Techniques such as MR spectroscopy, FDG-PET, or new PET tracers, for example, ¹¹C-alphamethyl tryptophan, may infer the presence of abnormality, but specificity needs to be established in this particular cohort of patients.

Perspectives

Our approach to classify three isolated FCD Type I variants will need reevaluation for its feasibility in clinical practice. As there is still no clue for underlying pathomechanisms, the Task Force is confident that scientific studies addressing more homogeneous groups of FCD variants will improve our understanding of this disease entity.

One limitation of this clinicopathologic classification system has to be also mentioned. If only small, fragmented, or nonrepresentative surgical tissue specimens were submitted for histopathologic diagnosis, the distinction between isolated and associated FCD subgroups and variants will be difficult to obtain. If no specific diagnosis can be achieved,

a descriptive formulation of microscopic features should be given (Fig. S1). We do not recommend the use of "probable or suspect FCD" as diagnostic terms.

FOCAL CORTICAL DYSPLASIA TYPE II

Definition: Focal cortical dysplasia Type II is a malformation presenting with disrupted cortical lamination and specific cytologic abnormalities, which differentiates FCD Type IIa (dysmorphic neurons without balloon cells) from FCD Type IIb (dysmorphic neurons and balloon cells).

Focal cortical dysplasia with dysmorphic neurons (FCD Type IIa)

Histopathologic findings

The hallmark of this FCD variant is the presence of dysmorphic neurons, which present with a significantly enlarged cell body and nucleus, malorientation, abnormally distributed intracellular Nissl substance, and cytoplasmic accumulation of neurofilament proteins. There are no balloon cells present (to be confirmed by immunohistochemistry). Discrimination of individual cortical layers is almost impossible (with the exception of layer 1). Other cortical layer abnormalities are frequently encountered and should not be separately classified, including abnormal isocortical layer organization adjacent to the main lesion, as well as heterotopic neurons in layer 1 or white matter.

Dysmorphic neurons (Fig. 3E,F) were first described by Crome (1957) and Taylor et al. (1971). Dysmorphic neurons are exclusively characterized by the following set of severe cytologic abnormalities: (1) Neuronal cell diameters are significantly enlarged, ranging from 16–43 μ m compared to 12–25 μ m in normal-appearing pyramidal neurons in layer 3; (2) The cell nucleus diameter is also significantly enlarged, ranging from 15–28 μ m compared to 10–18 μ m in normal pyramidal cells in layer 3; (3) Nissl substance is aggregated and displaced toward the cell membrane; (4) phosphorylated (antibody 2F11) and nonphosphorylated neurofilament isoforms (SMI-32) accumulate in their

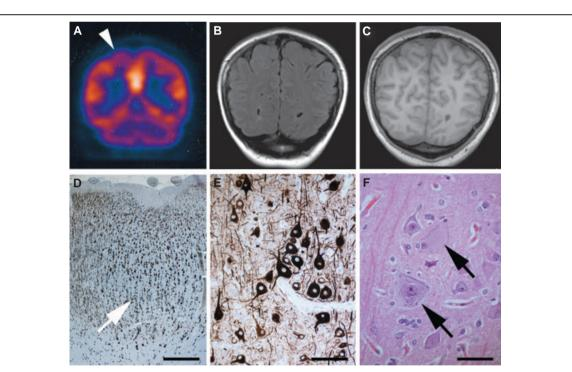

Figure 3.

Imaging and histopathologic findings in FCD Type IIa. FCD Type IIa in an 18-year-old female patient with refractory seizures from age 5 years that would start with sensory disturbance in the left foot. (A) ¹⁸F-FDG-PET showing an area of slight hypometabolism in the superior, medial right parietal lobe (arrowhead). (B) Coronal T₂-FLAIR did not reveal definitely abnormal signal intensities. (C) Coronal T₁-weighted MRIs were also reported normal. Please note the different orientation of the planes of the PET and MR images. The MRI is oblique coronal, so that the inferior part of the image is posterior to that seen on the PET. (D) Microscopic inspection of surgical specimen revealed severe cortical dyslamination (arrow) without distinguishable layer formation (except layer 1). NeuN immuno-histochemistry. Scale bar = 1000 μ m. Section thickness = 15 μ m. (E) Abundant dysmorphic neurons with dense accumulation of dysmorphic neurons (arrows) depicted from same area shown in E (H&E stain). Note their variable morphologic appearance, which may also result from plane of sectioning. No balloon cells can be recognized. Scale bar = 30 μ m. Section thickness = 4 μ m. *Epilepsia* © ILAE

cytoplasm (Fig. 3E). Cell shape is not a defining hallmark of this peculiar cell type, as these cells can present with pyramidal or interneuronal phenotypes. Dysmorphic neurons can be distributed throughout the entire cortical thickness or locate within the white matter. The demarcation from FCD Type IIa toward adjacent normal-appearing neocortex is variably ranging from a "sharp" to "smooth" transition. In the latter examples, isolated dysmorphic neurons can be identified distant from the core of the main lesion. In addition, multiple FCD Type II lesions have been recognized individually contributing to seizure generation (Fauser et al., 2009).

Cortical dyslamination (Fig. 3D) is always present. It differs from that described for FCD Type I, in which individual cortical layers are obscured or cortical thickness may be decreased. In FCD Type II, there is no identifiable cortical layering except layer 1. Whether cortical thickness is normal or increased remains to be clarified but it is likely not changed significantly (Andres et al., 2005; Chandra et al., 2007). One obvious difficulty is, however, to delineate the precise border between cortex and white matter. In addition, thickness measurements need always to be performed at the "center of lesion" rather than being randomly selected.

Junction at gray/white matter is usually blurred with increased heterotopic neurons in white matter. These neurons may also be dysmorphic. The precise border between cortex and white matter is usually difficult to delineate.

Focal cortical dysplasia with dysmorphic neurons and balloon cells (FCD Type IIb)

Histopathologic findings

The hallmark of this FCD variant is the presence of dysmorphic neurons (significantly enlarged with accumulation of neurofilament proteins) and balloon cells (Sisodiya et al., 2009). Cortical lamination is frequently disrupted with the exception of layer 1 (Fig. 4E). The myelin content may also be altered in underlying subcortical white matter. Other cortical layer abnormalities are frequently encountered and should not be separately classified, including abnormal isocortical layer organization adjacent to the main lesion, as well as heterotopic neurons in layer 1 or white matter. Histopathologically similar lesions are observed in cortical tubers and other gross MCDs, that is, hemimegalencephaly or schizencephaly.

Balloon cells present with a large cell body and opalescent glassy eosinophilic cytoplasm [using hematoxylin and eosin (H&E) stain], which lacks Nissl substance (Fig. 4H). Multiple nuclei are often present, and small nuclei may be joined by nuclear "bridges." Balloon cells can occur at any cortical location (including layer 1) and are often found in the underlying white matter. Balloon cells may gather in small aggregates but can also be found displaced within adjacent "normal" brain tissue. Balloon cells commonly accumulate intermediate filaments vimentin and nestin (Garbelli et al.,

1999; Urbach et al., 2002). They have variable glial fibrillary acidic protein (GFAP) and neurofilament staining patterns. In rare examples, coexpression of both markers was reported suggesting glial and neuronal lineage determination, that is, intermediate cells (Talos et al., 2008). Balloon cells may also express the GFAP-delta variant (Martinian et al., 2009), or other stem cell markers, that is, SOX2, CD133, beta-1 integrins, or the onco-fetal antigen CD34 (Fauser et al., 2004; Yasin et al., 2010). Balloon cells and giant cells have gross histomorphologic similarities [according to NIH Consensus Meeting in 2000; (Hyman & Whittemore, 2000)], and which can be observed in cortical tubers from patients with tuberous sclerosis complex (TSC). Despite the similarities between both cell types, which may not be distinguishable by routine histomorphologic workup, we will refer to the term "balloon cell" in our classification to specify this cell population in FCD Type IIb.

Dysmorphic neurons. There is no obvious cytologic difference between dysmorphic neurons observed in FCD Type IIa or Type IIb (Figs 3F vs. 4F).

Intermediate cells. In vitro electrophysiologic recordings as well as immunohistochemical analysis showed a broad spectrum of abnormal membrane properties and phenotypic specifications in cells obtained from surgical FCD Type IIb lesions. Whereas balloon cells mostly presented with gliallike features, dysmorphic neurons (pyramidal-like or interneuronal-like variants) revealed atypical hyperexcitable intrinsic membrane properties (Cepeda et al., 2006; Andre et al., 2007). Hence, there is a rare cell type, which shares glial and neuronal features and which may be defined as "intermediate-like" cells, as already shown in TSC (Talos et al., 2008).

Cortical dyslamination. Like in Type IIa, cortical dyslamination is a hallmark of FCD Type IIb, and the border toward layer 1 often remains visible (Fig. 4E).

Borders between gray and white matter. The boundary between gray and white matter is always blurred in FCD Type IIb.

Altered myelin content in white matter. There is usually a reduction of myelin staining in the underlying white matter, which can be histochemically verified using Luxol-Fast-Blue or similar appropriate staining protocols during routine neuropathologic workup of surgical specimens (Fig. 4D). However, to date there are no published data available clarifying the origin of reduced myelin content or suggesting significant differences between FCD subgroups.

Imaging

FCD Type IIb is often characterized by hypo-, de-, or dysmyelination in the subcortical white matter. On T_1 -weighted images, such changes cause blurring of the gray–white matter junction and mimic increased cortical thickness (Colombo et al., 2009). Increased subcortical white matter signal is visible on T_2 -weighted images and T_2 -FLAIR images (Fig. 4A). However, the cortex can be seen to have

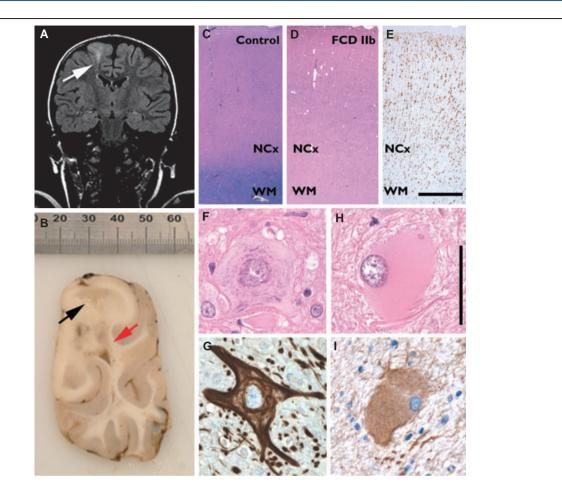

Figure 4.

Imaging and histopathologic findings in FCD Type IIb. (**A**) The "transmantle-sign" in T₂-FLAIR imaging is characterized by a funnel-like hyperintensity (arrow) tapering from the gyrus to the ventricle. (**B**) Inspection of the surgical specimen reveals a distinct correlation between T₂-FLAIR hyperintensity and lack of normal myelin content (black arrow points to grayish subcortical areas), which can be identified from the subcortical white matter to the ventricle (red arrow). (**C**) H&E staining combined with Luxol-Fast-Blue (H&E-LFB) allows visualization of a sharp boundary between neocortex (NCX) and white matter (WM) in a control subject. (**D**) H&E-LFB. In this FCD Type IIb specimen, the myelin content is significantly reduced (see also macroscopic image in B). (**E**) NeuN immunohistochemistry, 4-µm paraffin embedded serial section to **D**. Severe cortical dyslamination is visible (with the exception of layer 1). In addition, cortical thickness is increased and not distinguishable from WM border (same magnification as **C** and **D**). Scale bar = 1 mm. (**F**) In FCD Type IIb, enlarged dysmorphic neurons present with a huge nucleus and abnormal intracytoplasmic Nissl aggregates. (**G**) Antibodies to nonphosphorylated neurofilament proteins (SMI32) reveal aberrant NFP accumulation in a dysmorphic neuron. (**H**) Balloon cells are another hallmark of this FCD variant. Scale bar = 50 µm, applies also to **F**, **G**, and **I**. (**I**) Balloon cells express the intermediate filament vimentin. **E**, **G**, and **I**: 4-µm paraffin-embedded sections, counterstained with hematoxylin. *Epilepsia* (**C**) ILAE

normal thickness on T_2 -weighted images. The white matter signal alterations frequently taper from the crown of a gyrus or bottom of a sulcus toward the ventricle, reflecting the involvement of radial glial-neuronal units. This "transmantle sign," first described by Barkovich in 1997, is almost exclusively found in FCD Type IIb, but its detection depends largely on an optimized angle and thin MRI sectioning (Barkovich et al., 1997). Blurring between cortex and white matter on T_1 -weighted and T_2 -FLAIR images is often more pronounced than in FCD Type I. Frequently, the border appears sharp on T_2 -weighted images. Abnormal cortical gyration and sulcation, better evaluated on three-dimensional (3D) surface rendering, are frequent findings in FCD Type IIb, and sometimes focal enlargement of the subarachnoid spaces seems to point to the dysplastic lesion, assisting in the diagnosis. In contrast, FCD Type IIa is not always detected on in vivo MRI and is harder to identify than FCD Type IIb.

Clinical and electrophysiologic findings

Data suggest that individuals with FCD Type II coming to surgery have a younger age of seizure onset, shorter

epilepsy duration, and increased seizure frequency compared to FCD Type I (Palmini et al., 2004; Fauser et al., 2006, Lerner et al., 2009), although not consistently (Kresk et al. 2009); these factors will also be influenced by the extent of the lesion. Seizure presentation itself will be age and location related. There is a characteristic interictal intralesional electrical activity detectable in FCD Type IIb. Intracerebral recordings (stereo-EEG) are usually characterized by total absence of background activity and a distinctive pattern of repetitive, high amplitude, fast spikes, followed by high amplitude slow waves, interspersed with relatively flat periods. Repetitive bursts of low-amplitude high frequency oscillations interspersed with flat periods can also be seen. Similar patterns can be obtained from subdural and epidural (sometimes also by surface) EEG recordings. During drowsiness and slow sleep, fast spikes become more prominent, increase in frequency, and tend to spread into contiguous nonlesional areas (Nobili et al., 2009). During rapid eye movement (REM) sleep, there is a marked decrease in electrical abnormalities.

Perspectives

A yet-unresolved issue addresses the clinical differentiation between FCD Type IIa and Type IIb, with respect to history, seizure presentation, electrophysiologic findings, MRI features, or surgical procedures and postsurgical seizure control after complete lesionectomy. If no such differences can be identified in the future, the distinction between both variants will need careful reconsideration. Yet the histopathologic distinction between FCD Type IIa and Type IIb may be problematic, if nonrepresentative or small surgical specimens were submitted for microscopic inspection. New biomarkers including imaging, immunohistochemical stainings, or genetic profiling may be helpful for resolving this obstacle.

Abnormal cortical lamination will be detectable in the vicinity of both FCD Type II variants. We are presently considering this association as a part of FCD Type II and not as a separate FCD Type III subtype, although we cannot exclude a specific role in epileptogenesis. In rare cases, FCD Type IIa or IIb will occur with other principal lesions, that is, hippocampal sclerosis, cavernomas, or tumors. We want to state explicitly that this association is classified as "Dual" or "Double" pathology (see Supporting Information on terminology issues) but not as FCD Type III variant.

FOCAL CORTICAL Dysplasia Type III

Definition: Focal cortical dysplasia Type III refers to cortical lamination abnormalities associated with a principal lesion, usually adjacent to or affecting the same cortical area/lobe. Four variants should be distinguished: FCD Type IIIa associated with hippocampal sclerosis; FCD Type IIIb associated with tumors; FCD Type IIIc associated with vascular malformations; and FCD Type IIId associated with any other principal lesion acquired during early life.

Focal cortical dysplasia associated with hippocampal sclerosis (FCD Type IIIa)

Histopathologic findings

In this variant the temporal cortex shows alterations in architectural organisation (cortical dyslamination) or cytoarchitectural composition (hypertrophic neurons outside layer 5) in patients with hippocampal sclerosis (HS, syn. Ammon's horn sclerosis). The etiology and pathogenesis of FCD Type IIIa remains to be determined but is likely related to the pathogenesis or effect of HS. Note that we do not consider HS with FCD Type IIIa as "Dual Pathology" (see Supporting Information).

The following patterns should be recognized as FCD Type IIIa variants:

HS with architectural abnormalities in the temporal lobe, that is, loss of layers 2 or 4. This category also includes the occurrence of hypertrophic neurons outside layer 5, which still share a pyramidal morphology and accumulate phosphorylated neurofilaments. This histopathologic variant may not be very different from isolated FCD Type I.

HS with temporal lobe sclerosis (TLS) (Thom et al., 2009).

- HS with TLS and heterotopic neurons in subcortical white matter.
- HS with TLS and small "lentiform" heterotopias in subcortical white matter.
- HS with small "lentiform" heterotopias in subcortical white matter.

The following patterns should not be included as FCD Type IIIa variants:

- 1 Neuronal cell loss confined to hippocampus, amygdala, or entorhinal cortex, that is, mesial temporal sclerosis (MTS)
- **2** HS with heterotopic neurons in the deep white matter of temporal lobe, but no other architectural alteration. Neuronal heterotopia includes also blurring of gray/ white matter junction. The pathogenic and epileptogenic significance of this frequent finding has yet to be clarified.
- **3** HS and any other principal lesion in the temporal lobe, that is, tumors, FCD Type IIa/IIb, vascular malformations, glial scars, or MCDs (other than FCD Type IIIa) should be classified as "Dual Pathology."

Temporal lobe sclerosis

In HS patients, an abnormal band of small and clustered "granular" neurons can be observed in the outer part of layer 2 in approx. 10% of temporal lobe surgical specimens, designated as TLS (Garbelli et al., 2006; Thom et al., 2009). TLS is likely to present severe neuronal cell loss in layers 2 and 3 with associated laminar gliosis

167

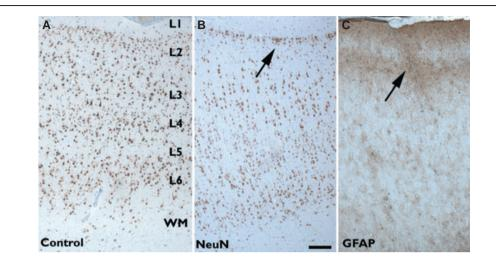

Figure 5.

Histopathologic findings in FCD Type IIIa. (A) Normal cortical layering (L1–L6) observed adjacent to lesion shown in B. NeuN immunoreactivity. (B) A characteristic finding in approx. ten percent of MTLE patients is "Temporal lobe sclerosis" at the interface between layers 2 and 3 (arrow) (Thom et al., 2009). In this patient, MRI signals within the temporal lobe were reported normal. Scale bar = 200 μ m, applies also to A and C. (C) There is laminar astrogliosis below temporal lobe sclerosis (arrow), indicating neuronal cell loss in layers 2/3. GFAP immunoreactivity. *Epilepsia* © ILAE

(GFAP-positive astrogliosis; Fig. 5C) and cortical reorganization. Horizontal bundles of myelinated axons can be observed to a variable degree in these cases using H&E Luxol-Fast-Blue stainings. In 40% of HS/TLS cases more severe involvement of the temporal pole is seen, whereas extensive involvement throughout the temporal lobe occurs in 20%. There is no correlation between this FCD variant and MRI findings in these patients.

Small "lentiform" heterotopias or heterotopic neurons in white matter

In HS patients, small "lentiform" nodular heterotopias can be identified within the temporal lobe (Fig. 6E,F). They usually remain undetected by MRI (Meroni et al., 2009). Radial orientation along the gray/white matter junction is characteristic and cellular composition is usually formed by projecting neurons. These small "lentiform" heterotopias are distinct from the larger nodular heterotopias, which are readily identified by MRI, may be present in any location of the white matter, and are histologically characterized by projecting and local circuit neurons (Meroni et al., 2009). A diagnostic pitfall results from a similar normal anatomic structure located within the depth of the temporal lobe close to the claustrum.

Another frequent alteration presents with isolated heterotopic neurons either at (1) the gray/white matter junction (Fig. 6C) or (2) in deep subcortical white matter location (Fig. 6D). Both findings are often encountered in surgical specimens obtained from epilepsy patients, although its pathogenic or epileptogenic significance remains undetermined.

Hypertrophic neurons

In temporal lobe specimens obtained from patients with HS, hypertrophic neurons accumulating phosphorylated or nonphosphorylated neurofilament proteins can be observed in layers 2, 3, or 4 (see Appendix and Fig. 10). In normal "control" human cortex, these pyramidal neurons are usually allocated to layer 5. [Please note that staining intensities with nonphosphorpylated neurofilament protein (NFP) antibodies (i.e., SMI 32) increase with age and that neuronal hypertrophy can be observed also in non–epilepsy-related pathologies.

Focal cortical dysplasia associated with tumors (FCD Type IIIb)

Histopathologic findings

The histopathologic hallmark of this new FCD variant is an altered architectural (cortical dyslamination, hypoplasia without six-layered structure), and/or cytoarchitectural composition (hypertrophic neurons) of the neocortex, which occur adjacent to tumors (ganglioglioma, dysembryoplastic neuroepithelial tumor (DNT, syn. DNET), or other epilepsy-associated neoplasms [for review see (Blumcke, 2009)]. It is important to exclude tumor infiltration in areas of cortical abnormalities before establishing the diagnosis of FCD. The etiology and pathogenesis of FCD Type IIIb remains to be determined, but it is likely an acquired process. It should not be considered, therefore, as "Double Pathology" (see Supporting Information).

From a histopathologic standpoint cortical architecture may be severely disturbed (infiltration by tumor cells need to

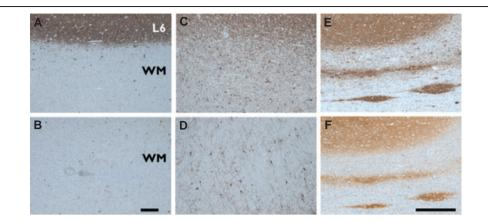

Figure 6.

Histopathologic findings in FCD Type IIIa (small "lentiform" heterotopia and heterotopic neurons with blurring of white matter boundary). (**A**) The boundary between gray and white matter is very sharp in normal-appearing neocortex. (**B**) Heterotopic neurons are a rare finding in normal deep white matter (Rojiani et al., 1996). (**C**) Blurring of the gray–white matter boundary in a surgical temporal lobe specimen obtained from a 39-year-old female patient with drug-resistant MTLE and hippocampal sclerosis. MRI signaling within the temporal lobe was reported normal. (**D**) Increased numbers of heterotopic neurons can be often observed in deep subcortical white matter (Emery et al., 1997). Same patient shown in **C**. (**E**) A rare finding is the observation of small "lentiform" heterotopias in the white matter of the temporal lobe obtained from a patient with HS. This abnormality was not reported by MRI prior to operation. (**F**) Synaptophysin staining of "lentiform" heterotopias shown in **E**. Scale bar in **B** = 200 μ m, applies also to **A**. **C**, and **D**. Scale bar in **F** = 500 μ m, applies also to **E**. MAP2-immunoreactivity in **A**–**D**. Four micrometers of paraffin-embedded sections counterstained with hematoxylin. *Epilepsia* (**C**) ILAE

be excluded) with a small cortical ribbon (hypoplasia) and effacement of six-layered organization (Fig. 7B). We cannot exclude, that the compromised cortical architecture results from an acquired dysplasia secondary to the development of the principal lesion. Notwithstanding, seizure activity may arise from altered networks in this affected cortical area.

Focal cortical dysplasia associated with vascular malformations (FCD Type IIIc)

Histopathologic findings

Alterations in architectural (cortical dyslamination, hypoplasia) or cytoarchitectural composition (hypertrophic neurons) occurs adjacent to vascular malformations (cavernomas, arteriovenous malformations, leptomeningeal vascular malformations, telangiectasias, meningioangiomatosis). The etiology and pathogenesis of FCD Type IIIc remains to be determined, but is likely an acquired process. It should not be considered, therefore, as "Double Pathology."

The histopathologic pattern is similar to that described for other FCD Type III variants, and can be identified adjacent to the principal lesion. Cortical architecture may be severely disturbed (Fig. 8B). However, we cannot exclude the possibility that the compromised cortical architecture is acquired secondary to the development of the principal lesion, but seizure activity may arise from altered networks in this affected cortical area (Ferrier et al., 2007).

FCDs may be associated with abnormal sulcation and are drained by a single, large vein. This might be interpreted as

a venous angioma on MRI scans. If the suspected angioma cannot be verified by histopathologic examination, the FCD likely occurs as "isolated" lesion and should be classified as FCD Type I or Type II variant, respectively.

Focal cortical dysplasia associated with other lesions acquired during early life (FCD Type IIId)

Histopathologic findings

The histopathologic hallmark of this new FCD variant is an altered architectural (cortical dyslamination, hypoplasia without six-layered structure) or cytoarchitectural composition (hypertrophic neurons) of the neocortex, which occurs adjacent to other lesions acquired during early life (not included into FCD Type IIIa–c). These lesions comprise a large spectrum including traumatic brain injury (Lombroso, 2000; Marin-Padilla et al., 2002), glial scarring after prenatal or perinatal ischemic injury or bleeding (Fig. 9), and inflammatory or infectious diseases, that is, Rasmussen encephalitis, limbic encephalitis, or bacterial or viral infections.

Focal cortical dysplasia associated with clinically suspected principal lesion, but lesion not available for histopathologic examination (FCD Type III, not otherwise specified, NOS)

If FCD Type I patterns are histopathologically detected in a patient with a clinically suspected principal lesion, but (1) the principal lesion is not available for microscopic

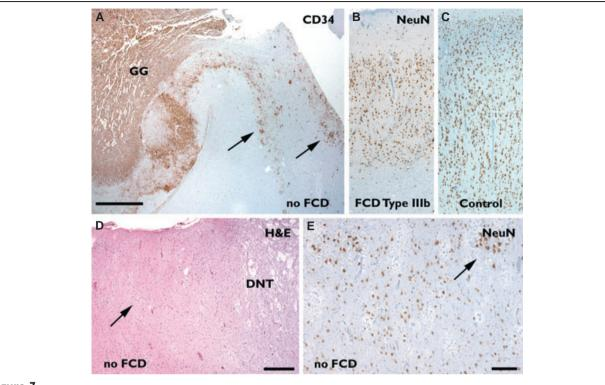

Figure 7.

Histopathologic findings in FCD Type IIIb. (**A**) CD34 immunoreactivity demarcated a ganglioglioma (GG). Abundant CD34 positive tumor aggregates can be identified within adjacent neocortex (arrows). This frequent infiltration pattern should not be confused with the diagnosis of FCD (no FCD). Scale bar = 1 mm. (**B**) Cortical dyslamination and hypoplasia adjacent to a ganglioglioma, but not infiltrated by tumor clusters, are a hallmark of FCD Type IIIb. (**C**) Normal cortical lamination adjacent to lesion shown in B at same magnification. (**D**) Histopathologic analysis identified a dysembryoplastic neuroepithelial tumor (DNT). Tumor aggregates can be detected in proximity to the mass lesion (arrow). H&E staining. Scale bar = 500 μ m, applies also to **B** and **C**. (**E**) Adjacent neocortex (NCx) revealed severely compromised cortical lamination (NeuN immunoreactivity). However, these clear cell tumor infiltrates contribute to the disrupted cortical architecture and should not be diagnosed as FCD (no FCD). Scale bar = 200 μ m. Four micrometers of parafin-embedded sections.

Epilepsia © ILAE

inspection (entire sample should be embedded and sectioned for microscopic inspection), or (2) tissue may not be available for microscopic analysis after the surgical procedure, the neuropathologic diagnosis of FCD Type III (NOS) should be considered (Fig. S1).

Clinical and electrophysiologic presentation in FCD Type III

The cohort of HS patients with FCD Type IIIa has not yet been characterized with respect to clinical presentations and electroclinical findings. Previous studies have described some of these patients, with respect to the generation of ictal and interictal activity (Maillard et al., 2004; Chabardes et al., 2005). Another study (Fauser & Schulze-Bonhage, 2006) specifically correlated ictal onset patterns in temporal lobe epilepsy patients with respective histopathology, that is, HS and FCD Type I (according to Palmini's classification system). Approximately 40% of seizures arise from the amygdala/hippocampus complex, 35% from the temporal neocortex (including the cortical dysplasia), 22% were simultaneously recorded from both sites, and 2% from other regions. The interictal patterns obtained from FCDs in the temporal regions were similar to those seen over extratemporal areas. This study showed that dysplastic tissue in the temporal neocortex is often epileptogenic (Fauser & Schulze-Bonhage, 2006).

Perspectives

Meta-analysis of studies addressing the clinical presentation and histopathologic alterations in patients with FCD Type I (according to previous Palmini classification) demonstrate a very large variability (Blumcke et al., 2009). Postsurgical outcome was also less comparable between studies, with a broad range of Engel 1 seizure control in 21-67% of operated patients. One obstacle is that different cohorts were included, that is, children versus adults and isolated versus HS-associated

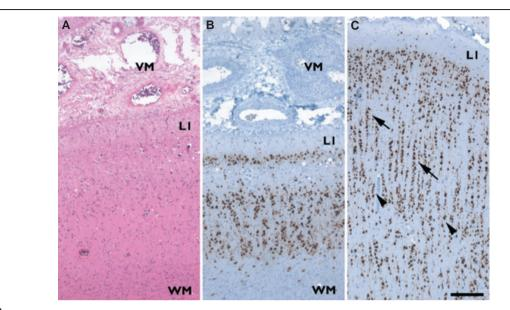

Figure 8.

Histopathologic findings in FCD Type IIIc associated with a vascular malformation. Twenty-one-year-old male patient with drug-resistant seizures and a leptomeningeal vascular malformation in the right temporooccipital lobe. (A) Histopathologic specimen showing a vascular malformation (VM) in the subarachnoidal space. H&E staining. (B) Four micrometers of paraffin-embedded serial section to A. NeuN immunohistochemistry. The neocortex below the vascular malformation is atrophic and revealed severe tangential dyslamination with almost complete loss of layers 3 and 4 (FCD Type IIIc). (C)Adjacent to the vascular malformation and tangential dyslamination shown in **B**, microcolumnar (radial) dyslamination was also recognized in this patient (arrows). Arrowheads point to layer 4, which is less clearly distinguishable. NeuN immunohistochemistry. Scale bar = 200 μ m, applies also to **A** and **B**. Epilepsia © ILAE

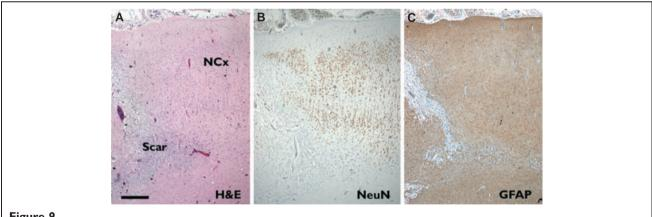

Figure 9.

Histopathologic findings in FCD Type IIId associated with a gliomesodermal scar. (A) Gliomesodermal scarring in a 9-year-old patient with perinatal hemorrhagic brain injury. NCx, neocortex; HE, Hematoxylin-Eosin staining. (B) NeuN labeling revealed disruption of cortical layering and abundant microcolumnar arrangement of cortical neurons. (C) Pronounced reactive astrogliosis (GFAP) is a common finding in gliomesodermal scarring. Scale bar in $A = 500 \mu m$, applies also to B and C. Epilepsia © ILAE

FCD variants. The data suggest, therefore, that different clinicopathologic entities were encountered within the Palmini classification of FCD Type I. The major objective of the proposed new FCD classification system is to separate these different entities (FCD Type I vs. Type III). The most reliable strategy to classify these

subtypes is a histopathologic distinction between isolated and associated FCD subtypes (Spreafico & Blumcke, 2010). Yet, the histopathologic distinction between isolated and associated FCD variants remains problematic if nonrepresentative or small surgical specimens were submitted for microscopic inspection. The development

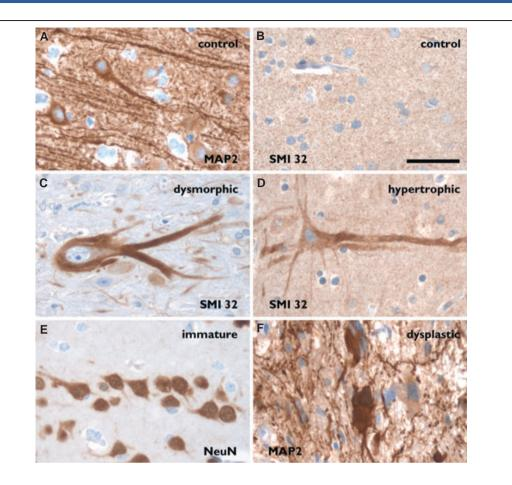

Figure 10.

Abnormal cell types in FCD. Representative examples of abnormal cell types in FCD variants. All images were taken at same magnification (scale bar in $\mathbf{B} = 50 \ \mu m$) using recommended immunohistochemical markers (see Table S2). Four micrometers of paraffinembedded and formalin fixed specimens. (**A**, **B**) biopsy control samples from layer 3 (in **A**) and layer 2 (in **B**). (**C**) A dysmorphic neuron accumulating nonphosphorylated neurofilaments (antibody SMI 32) in a FCD Type IIb specimen. Also note significantly enlarged nucleus with prominent nucleolus. (**D**) This hypertrophic pyramidal neuron was observed at the border between layers 2 and 3 in an FCD Type IIIa specimen. (**E**) Microcolumn with alignment of immature, small diameter neurons. FCD Type la specimen. (**F**) In ganglio-gliomas, dysplastic neurons show bizarre morphology and multiple nucleoli. *Epilepsia* (**C**) ILAE

of new and reliable biomarkers will be helpful in resolving this obstacle.

We also need to address the issue of whether FCD Type IIIa is an acquired pathology with accompanying reorganizational dysplasia resulting from hippocampal sclerosis, rather than being a distinct pathologic entity. The latter would favor the hypothesis that HS is the consequence of chronic epileptogenicity of the temporal lobe due to the dysplasia. Several aspects argue for a common etiology between HS and FCD Type IIIa. Patients from both groups have a similar age at onset and a similar history of febrile seizures as an initial precipitating injury (Marusic et al., 2007); no other clinical differences have yet been identified between isolated HS and HS/FCD Type IIIa cases (Thom et al., 2009). Accordingly, postsurgical outcome is similar in patients with HS only and with FCD Type IIIa (Tassi et al., 2010). Notwithstanding, a standardized histopathologic evaluation of HS patterns also needs to be established by an international consensus. Atypical HS variants should be histopathologically identified, that is, predominant pyramidal cell loss in only CA4 or CA1 regions, as they may associate with a less favorable postsurgical outcome (Blumcke et al., 2007) or may account for the different types of temporal lobe seizures in TLE patients (Kahane & Bartolomei, 2010).

Reorganization of the cortical cytoarchitecture can be observed adjacent to a destructive cortical pathology including an infarct, chronic encephalitis, traumatic brain injury, or vascular malformation (Hart et al., 1998; Kremer et al., 2002; Marin-Padilla et al., 2002). It is likely to be a reflection of the ongoing plasticity and response to injury of the maturing as well as adult cortex. If acquired in the early years there are likely to be additional abnormalities of the

myeloarchitecture. Such acquired dysplasias should be distinguished from primary dysplasias. We believe that the term "progressive cortical dysplasia" (Marin-Padilla et al., 2002) may be misleading and should be replaced by FCD Type IIId.

Architectural or cytoarchitectural disorganization can always be identified in the vicinity of gross malformations of cortical development, that is, with polymicrogyria, hemimegalencephaly, schizencephaly, nodular heterotopia, or cortical tubers. We, therefore, suggest not including these abundant architectural and/or cytoarchitectural disorganization patterns as specific FCD Type III variants until studies show that the presence of such dysplasias relate to divergent clinical outcome.

In rare cases, FCD Type IIa or Type IIb will occur with other principal lesions, that is, cavernomas or tumors. We want to state explicitly, that this association is classified as "Double" pathology (see Supporting Information on terminology issues) but not FCD Type III variant, as both lesions have most likely an independent pathogenesis. The same applies for the rare association between FCD Type IIa/IIb with hippocampal sclerosis, which should be classified as "Dual Pathology," although this important issue will need further scientific elaboration.

ACKNOWLEDGMENTS

We kindly acknowledge funding from the European Community (LSH-CT-2006-037315 EPICURE). We are grateful to Dr. Roland Coras (Dept. of Neuropathology, University Hospital Erlangen, Germany) for his helpful comments on the manuscript. H.V.V. was supported in part by the Daljit S. and Elaine Sarkaria Chair in Diagnostic Medicine. GWM and CC were supported by NIH R01 NS38992. Dr. Duncan has received funds from Janssen-Cilag, UCB, GSK and Eisai in the last 12 months. Dr. Mathern has received support from the International League Against Epilepsy in his role as Chair of the Strategic Taskforce, and has served as a paid consultant for Data Management Committee of Neuropace, Inc.

DISCLOSURE

We confirm that we have read the Journal's position on issues involved in ethical publication and affirm that this report is consistent with those guidelines. The remaining authors have no conflicts of interest to disclose.

REFERENCES

- Andre VM, Wu N, Yamazaki I, Nguyen ST, Fisher RS, Vinters HV, Mathern GW, Levine MS, Cepeda C. (2007) Cytomegalic interneurons: a new abnormal cell type in severe pediatric cortical dysplasia. J Neuropathol Exp Neurol 66:491–504.
- Andres M, Andre VM, Nguyen S, Salamon N, Cepeda C, Levine MS, Leite JP, Neder L, Vinters HV, Mathern GW. (2005) Human cortical dysplasia and epilepsy: an ontogenetic hypothesis based on volumetric MRI and NeuN neuronal density and size measurements. *Cereb Cortex* 15:194–210.
- Barkovich AJ, Kjos BO, Jackson DE Jr, Norman D. (1988) Normal maturation of the neonatal and infant brain: MR imaging at 1.5 T. *Radiology* 166:173–180.
- Barkovich AJ, Kuzniecky RI, Bollen AW, Grant PE. (1997) Focal transmantle dysplasia: a specific malformation of cortical development. *Neurology* 49:1148–1152.

- Barkovich AJ, Kuzniecky RI, Jackson GD, Guerrini R, Dobyns WB. (2005) A developmental and genetic classification for malformations of cortical development. *Neurology* 65:1873–1887.
- Battaglia G, Becker AJ, Loturco J, Represa A, Baraban SC, Roper SN, Vezzani A. (2009) Basic mechanisms of MCD in animal models. *Epileptic Disord* 11:206–214.
- Blumcke I. (2009) Neuropathology of focal epilepsies: a critical review. *Epilepsy Behav* 15:34–39.
- Blumcke I, Pauli E, Clusmann H, Schramm J, Becker A, Elger C, Merschhemke M, Meencke HJ, Lehmann T, von Deimling A, Scheiwe C, Zentner J, Volk B, Romstock J, Stefan H, Hildebrandt M. (2007) A new clinico-pathological classification system for mesial temporal sclerosis. *Acta Neuropathol* 113:235–244.
- Blumcke I, Vinters HV, Armstrong D, Aronica E, Thom M, Spreafico R. (2009) Malformations of cortical development and epilepsies. *Epileptic Disord* 11:181–193.
- Blumcke I, Pieper T, Pauli E, Hildebrandt M, Kudernatsch M, Winkler P, Karlmeier A, Holthausen H. (2010) A distinct variant of focal cortical dysplasia type I characterized by magnetic resonance imaging and neuropathological examination in children with severe epilepsies. *Epileptic Disord* 12:172–180.
- Cendes F, Cook MJ, Watson C, Andermann F, Fish DR, Shorvon SD, Bergin P, Free S, Dubeau F, Arnold DL. (1995) Frequency and characteristics of dual pathology in patients with lesional epilepsy. *Neurology* 45:2058–2064.
- Cepeda C, Andre VM, Levine MS, Salanion N, Miyata H, Vinters HV, Mathern GW. (2006) Epileptogenesis in pediatric cortical dysplasia: the dysmature cerebral developmental hypothesis. *Epilepsy Behav* 9:219–235.
- Chabardes S, Kahane P, Minotti L, Tassi L, Grand S, Hoffmann D, Benabid AL. (2005) The temporopolar cortex plays a pivotal role in temporal lobe seizures. *Brain* 128:1818–1831.
- Chamberlain WA, Cohen ML, Gyure KA, Kleinschmidt-Demasters BK, Perry A, Powell SZ, Qian J, Staugaitis SM, Prayson RA. (2009) Interobserver and intraobserver reproducibility in focal cortical dysplasia (malformations of cortical development). *Epilepsia* 50:2593–2598.
- Chandra PS, Salamon N, Nguyen ST, Chang JW, Huynh MN, Cepeda C, Leite JP, Neder L, Koh S, Vinters HV, Mathern GW. (2007) Infantile spasm-associated microencephaly in tuberous sclerosis complex and cortical dysplasia. *Neurology* 68:438–445.
- Chassoux F, Devaux B, Landre E, Turak B, Nataf F, Varlet P, Chodkiewicz JP, Daumas-Duport C. (2000) Stereoelectroencephalography in focal cortical dysplasia: a 3D approach to delineating the dysplastic cortex. *Brain* 123(Pt 8):1733–1751.
- Colombo N, Salamon N, Raybaud C, Ozkara C, Barkovich AJ. (2009) Imaging of malformations of cortical development. *Epileptic Disord* 11:194–205.
- Coras R, Siebzehnrubl FA, Pauli E, Huttner HB, Njunting M, Kobow K, Villmann C, Hahnen E, Neuhuber W, Weigel D, Buchfelder M, Stefan H, Beck H, Steindler DA, Blümcke I. (2010) Low proliferation and differentiation capacities of adult hippocampal stem cells correlate with memory dysfunction in humans. *Brain* 18 August [Epub ahead of print].
- Crome L. (1957) Infantile cerebral gliosis with giant nerve cells. J Neurol Neurosurg Psychiatry 20:117–124.
- Ding SL, Van Hoesen GW, Cassell MD, Poremba A. (2009) Parcellation of human temporal polar cortex: a combined analysis of multiple cytoarchitectonic, chemoarchitectonic, and pathological markers. J Comp Neurol 514:595–623.
- Emery JA, Roper SN, Rojiani AM. (1997) White matter neuronal heterotopia in temporal lobe epilepsy: a morphometric and immunohistochemical study. J Neuropathol Exp Neurol 56:1276–1282.
- Fauser S, Becker A, Schulze-Bonhage A, Hildebrandt M, Tuxhorn I, Pannek HW, Lahl R, Schramm J, Blumcke I. (2004) CD34-immunoreactive balloon cells in cortical malformations. *Acta Neuropathol (Berl)* 108:272–278.
- Fauser S, Schulze-Bonhage A. (2006) Epileptogenicity of cortical dysplasia in temporal lobe dual pathology: an electrophysiological study with invasive recordings. *Brain* 129:82–95.
- Fauser S, Huppertz HJ, Bast T, Strobl K, Pantazis G, Altenmueller DM, Feil B, Rona S, Kurth C, Rating D, Korinthenberg R, Steinhoff BJ, Volk B, Schulze-Bonhage A. (2006) Clinical characteristics in focal cortical

173

dysplasia: a retrospective evaluation in a series of 120 patients. *Brain* 129 (Pt 7):1907–1916.

- Fauser S, Sisodiya SM, Martinian L, Thom M, Gumbinger C, Huppertz HJ, Hader C, Strobl K, Steinhoff BJ, Prinz M, Zentner J, Schulze-Bonhage A. (2009) Multi-focal occurrence of cortical dysplasia in epilepsy patients. *Brain* 132:2079–2090.
- Ferrier CH, Aronica E, Leijten FS, Spliet WG, Boer K, van Rijen PC, van Huffelen AC. (2007) Electrocorticography discharge patterns in patients with a cavernous hemangioma and pharmacoresistent epilepsy. *J Neurosurg* 107:495–503.
- Gambardella A, Palmini A, Andermann F, Dubeau F, Da Costa JC, Quesney LF, Andermann E, Olivier A. (1996) Usefulness of focal rhythmic discharges on scalp EEG of patients with focal cortical dysplasia and intractable epilepsy. *Electroencephalogr Clin Neurophysiol* 98:243– 249.
- Garbelli R, Munari C, De Biasi S, Vitellaro-Zuccarello L, Galli C, Bramerio M, Mai R, Battaglia G, Spreafico R. (1999) Taylor's cortical dysplasia: a confocal and ultrastructural immunohistochemical study. *Brain Pathol* 9:445–461.
- Garbelli R, Meroni A, Magnaghi G, Beolchi MS, Ferrario A, Tassi L, Bramerio M, Spreafico R. (2006) Architectural (Type IA) focal cortical dysplasia and parvalbumin immunostaining in temporal lobe epilepsy. *Epilepsia* 47:1074–1078.
- Hart YM, Andermann F, Robitaille Y, Laxer KD, Rasmussen T, Davis R. (1998) Double pathology in Rasmussen's syndrome: a window on the etiology? *Neurology* 50:731–735.
- Hildebrandt M, Pieper T, Winkler P, Kolodziejczyk D, Holthausen H, Blumcke I. (2005) Neuropathological spectrum of cortical dysplasia in children with severe focal epilepsies. *Acta Neuropathol* 110:1–11.
- Hyman MH, Whittemore VH. (2000) National Institutes of Health consensus conference: tuberous sclerosis complex. Arch Neurol 57:662–665.
- Kahane P, Bartolomei F. (2010) Temporal lobe epilepsy and hippocampal sclerosis: lessons from depth EEG recordings. *Epilepsia* 51(suppl 1):59–62.
- Kremer S, De Saint Martin A, Minotti L, Grand S, Benabid AL, Pasquier B, Kahane P. (2002) Focal cortical dysplasia possibly related to a probable prenatal ischemic injury. *J Neuroradiol* 29:200–203.
- Krsek P, Maton B, Korman B, Pacheco-Jacome E, Jayakar P, Dunoyer C, Rey G, Morrison G, Ragheb J, Vinters HV, Resnick T, Duchowny M. (2008) Different features of histopathological subtypes of pediatric focal cortical dysplasia. *Ann Neurol* 63:758–769.
- Krsek P, Pieper T, Karlmeier A, Hildebrandt M, Kolodziejczyk D, Winkler P, Pauli E, Blumcke I, Holthausen H. (2009) Different presurgical characteristics and seizure outcomes in children with focal cortical dysplasia type I or II. *Epilepsia* 50:125–137.
- Lerner JT, Salamon N, Hauptman JS, Velasco TR, Hemb M, Wu JY, Sankar R, Donald Shields W, Engel J Jr, Fried I, Cepeda C, Andre VM, Levine MS, Miyata H, Yong WH, Vinters HV, Mathern GW. (2009) Assessment and surgical outcomes for mild type I and severe type II cortical dysplasia: a critical review and the UCLA experience. *Epilepsia* 50:1310–1335.
- Lombroso CT. (2000) Can early postnatal closed head injury induce cortical dysplasia. *Epilepsia* 41:245–253.
- Maillard L, Vignal JP, Gavaret M, Guye M, Biraben A, McGonigal A, Chauvel P, Bartolomei F. (2004) Semiologic and electrophysiologic correlations in temporal lobe seizure subtypes. *Epilepsia* 45:1590– 1599.
- Marin-Padilla M, Parisi JE, Armstrong DL, Sargent SK, Kaplan JA. (2002) Shaken infant syndrome: developmental neuropathology, progressive cortical dysplasia, and epilepsy. *Acta Neuropathol (Berl)* 103:321–332.
- Martinian L, Boer K, Middeldorp J, Hol EM, Sisodiya SM, Squier W, Aronica E, Thom M. (2009) Expression patterns of glial fibrillary acidic protein (GFAP)-delta in epilepsy-associated lesional pathologies. *Neuropathol Appl Neurobiol* 35:394–405.
- Marusic P, Tomasek M, Krsek P, Krijtova H, Zarubova J, Zamecnik J, Mohapl M, Benes V, Tichy M, Komarek V. (2007) Clinical characteristics in patients with hippocampal sclerosis with or without cortical dysplasia. *Epileptic Disord* 9(Suppl 1):S75–S82.
- Meroni A, Galli C, Bramerio M, Tassi L, Colombo N, Cossu M, Lo Russo G, Garbelli R, Spreafico R. (2009) Nodular heterotopia: a neuropathological study of 24 patients undergoing surgery for drug-resistant epilepsy. *Epilepsia* 50:116–124.

- Mischel PS, Nguyen LP, Vinters HV. (1995) Cerebral cortical dysplasia associated with pediatric epilepsy. Review of neuropathologic features and proposal for a grading system. J Neuropathol Exp Neurol 54:137– 153.
- Nobili L, Cardinale F, Magliola U, Cicolin A, Didato G, Bramerio M, Fuschillo D, Spreafico R, Mai R, Sartori I, Francione S, Lo Russo G, Castana L, Tassi L, Cossu M. (2009) Taylor's focal cortical dysplasia increases the risk of sleep-related epilepsy. *Epilepsia* 50:2599– 2604.
- Palmini A, Gambardella A, Andermann F, Dubeau F, da Costa JC, Olivier A, Tampieri D, Gloor P, Quesney F, Andermann E, Paglioli-Neto E, Andermann LC, Leblanc R, Kim HI. (1995) Intrinsic epileptogenicity of human dysplastic cortex as suggested by corticography and surgical results. *Ann Neurol* 37:476–487.
- Palmini A, Najm I, Avanzini G, Babb T, Guerrini R, Foldvary-Schaefer N, Jackson G, Luders HO, Prayson R, Spreafico R, Vinters HV. (2004) Terminology and classification of the cortical dysplasias. *Neurology* 62:S2–S8.
- Rakic P. (1988) Specification of cerebral cortical areas. Science 241:170– 176.
- Rojiani AM, Emery JA, Anderson KJ, Massey JK. (1996) Distribution of heterotopic neurons in normal hemispheric white matter: a morphometric analysis. *J Neuropathol Exp Neurol* 55:178–183.
- Salamon N, Kung J, Shaw SJ, Koo J, Koh S, Wu JY, Lerner JT, Sankar R, Shields WD, Engel J Jr, Fried I, Miyata H, Yong WH, Vinters HV, Mathern GW. (2008) FDG-PET/MRI coregistration improves detection of cortical dysplasia in patients with epilepsy. *Neurology* 71:1594– 1601.
- Sisodiya SM, Fauser S, Cross JH, Thom M. (2009) Focal cortical dysplasia type II: biological features and clinical perspectives. *Lancet Neurol* 8:830–843.
- Spreafico R, Blumcke I. (2010) Focal cortical dysplasias: clinical implication of neuropathological classification systems. *Acta Neuropathol* 120:359–367.
- Talos DM, Kwiatkowski DJ, Cordero K, Black PM, Jensen FE. (2008) Cell-specific alterations of glutamate receptor expression in tuberous sclerosis complex cortical tubers. *Ann Neurol* 63:454–465.
- Tassi L, Colombo N, Garbelli R, Francione S, Lo Russo G, Mai R, Cardinale F, Cossu M, Ferrario A, Galli C, Bramerio M, Citterio A, Spreafico R. (2002) Focal cortical dysplasia: neuropathological subtypes, EEG, neuroimaging and surgical outcome. *Brain* 125:1719– 1732.
- Tassi L, Garbelli R, Colombo N, Bramerio M, Lo Russo G, Deleo F, Milesi G, Spreafico R. (2010) Type I focal cortical dysplasia: surgical outcome is related to histopathology. *Epileptic Disord* 12:181–191.
- Taylor DC, Falconer MA, Bruton CJ, Corsellis JA. (1971) Focal dysplasia of the cerebral cortex in epilepsy. J Neurol Neurosurg Psychiatry 34:369–387.
- Thom M, Eriksson S, Martinian L, Caboclo LO, McEvoy AW, Duncan JS, Sisodiya SM. (2009) Temporal lobe sclerosis associated with hippocampal sclerosis in temporal lobe epilepsy: neuropathological features. *J Neuropathol Exp Neurol* 68:928–938.
- Urbach H, Scheffler B, Heinrichsmeier T, von Oertzen J, Kral T, Wellmer J, Schramm J, Wiestler OD, Blumcke I. (2002) Focal cortical dysplasia of Taylor's balloon cell type: a clinicopathological entity with characteristic neuroimaging and histopathological features, and favorable postsurgical outcome. *Epilepsia* 43:33–40.
- Wolf HK, Wiestler OD. (1993) Surgical pathology of chronic epileptic seizure disorders. *Brain Pathol* 3:371–380.
- Yasin SA, Latak K, Becherini F, Ganapathi A, Miller K, Campos O, Picker SR, Bier N, Smith M, Thom M, Anderson G, Helen Cross J, Harkness W, Harding B, Jacques TS. (2010) Balloon cells in human cortical dysplasia and tuberous sclerosis: isolation of a pathological progenitor-like cell. Acta Neuropathol 120:85–96.

APPENDIX

Glossary of abnormal cell types

Dysmorphic neurons: essential component of FCD Types IIa and IIb. Their soma and nuclei are abnormally

large. They are disoriented in the cortex with abnormal aggregates of Nissl substance and phosphorylated or non-phosphorylated neurofilament accumulation in cytoplasm. They mostly represent altered pyramidal neurons but can also show features consistent with those of interneurons.

Hypertrophic neurons resemble large pyramidal cells of layer 5 abnormally located in layers 1, 2, 3, or 4. Dendrites' orientation and arborization may be altered, but there is no obvious intracellular pathology affecting the nucleus or Nissl substance.

Immature neurons develop from neuroblasts and have a small diameter and cell size (<250 mm²). They do not accumulate nonphosphorylated neurofilaments. They are observed in large numbers in vertically oriented microcolumns (FCD Type Ia).

Dysplastic neurons are the neuronal components of glioneuronal tumors, that is, gangliogliomas and dysembryoplastic neuroepithelial tumor.

Balloon cells have a large cell body with opaque eosinophilic cytoplasm that lacks Nissl substance on Hematoxylin and Eosin stains. They rarely express cytoplasmic/immunohistochemical differentiation with glial (GFAP) or neuronal markers (NFP). Multiple nuclei can be seen.

Footnote: There is considerable debate regarding the terminology used for abnormal cell types, which has been inconsistently used in previous classification systems. The following definitions were based on microscopic inspection of 4–7 μ m thin sectioned, formalin-fixed and paraffinembedded surgical specimens. Representative examples were given in Fig. 10.

Glossary of terminology

To avoid the confusion that has been created by various uses of descriptive and diagnostic terms pertaining to malformations of cortical development, we utilize in this revised classification system the following definitions:

Dysplasia (synonymous with dysgenesis and malformation): This is a general term referring to any tissue that is imperfectly developed in embryonic or fetal life. However, dysplasia is a diagnostic term used here to identify specific malformations of the cortex, the so-called focal cortical dysplasias (FCDs), irrespective of their diverse histologic appearances that are addressed by this classification system.

Heterotopia: misplaced tissue or cells within their normal organ of origin.

Hamartoma is a tumor-like non-neoplastic mass (>1 mm) of malformed tissue (Wolf & Wiestler, 1993), composed of normal cells in their normal site that exhibit disorganized architecture. A hamartia is a small glioneuro-nal lesion that is not grossly visible (<1 mm).

Ectopia is a normally formed organ or tissue in an abnormal site within the body. We do not refer to this definition in our classification system.

Dyslamination is a compromised tangential or radial organization of cortical architecture. It may be observed in any of the proposed FCD subtypes.

Dual Pathology is not yet comprehensively defined (Cendes et al., 1995), and is still ambiguously used in clinical and histopathologic practice. We propose the following definition: Dual Pathology refers only to patients with hippocampal sclerosis, who have a second principal lesion affecting the brain (which may be located also outside the ipsilateral temporal lobe), that is, tumor, vascular malformation, glial scar, limbic/Rasmussen encephalitis, or MCD (including FCD Type IIa/IIb). Ipsilateral temporopolar atrophy with increased T_2 signal changes on MRI is not included as its histopathologic correlate has yet to be specified. Of note, histopathologically confirmed architectural abnormalities in the temporal lobe associated with HS should not be diagnosed as FCD Type I or "Dual Pathology" but FCD Type IIIa.

Double Pathology refers to two independent lesions affecting one or multiple lobes, but not including hippocampal sclerosis. This definition assumes that both lesions evolve from an independent pathogenesis, i.e. a cavernoma in one cerebral hemisphere and a ganglioglioma in the other. Electrophysiology will be necessary to characterize the "most likely" epileptogenic lesion.

Principal lesions comprise any anatomical lesion with etiologically defined pathogenesis of either neoplastic, genetic, infectious, traumatic or metabolic origin. This includes the spectrum of epilepsy-associated tumors, vascular malformations, MCDs, encephalitis, traumatic scars, bleeding, vascular infarction, mitochondrial/metabolic dysfunction and genetic syndromes.

SUPPORTING INFORMATION

Additional Supporting Information may be found in the online version of this article:

Data S1. Mild malformations of cortical development (mMCDs).

Figure S1. Flow chart for histopathologic examination.

Table S1. Definitions of mild MCDs.

Table S2. Histochemical and immunohistochemical stains recommended for the histopathologic work-up of surgical FCD specimens.

Please note: Wiley-Blackwell is not responsible for the content or functionality of any supporting information supplied by the authors. Any queries (other than missing material) should be directed to the corresponding author for the article.